

Pencil in cap deformity seen in psoriasis arthritis



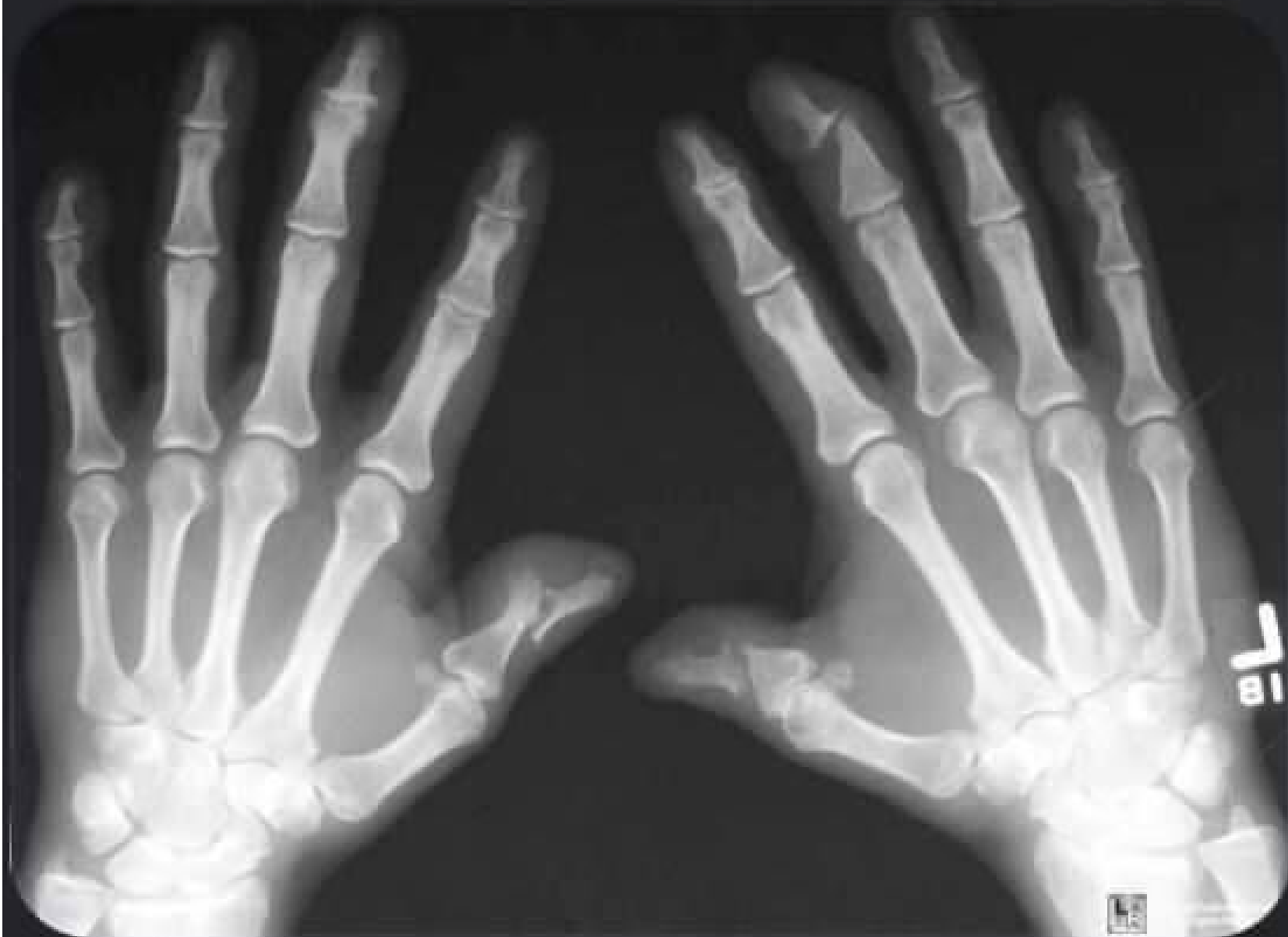

Match questio: Estrogen causes
thromboembolism

ACE causes cough

NSAID causes bronchospasm

Benzodiazepines causes respiratory
depression

Nitrofurantoin causes pleural effusion

Which of the following doesn't cause hepatomegaly: SLE, Sarcoidosis, Amyloidosis

3w Like Reply

A picture of pitting edema: which of the following doesn't cause a pitting edema: lymphedema

One of the following doesn't cause the picture manifestation: leukemia, cyclosporin, etoricoxib, scurvy

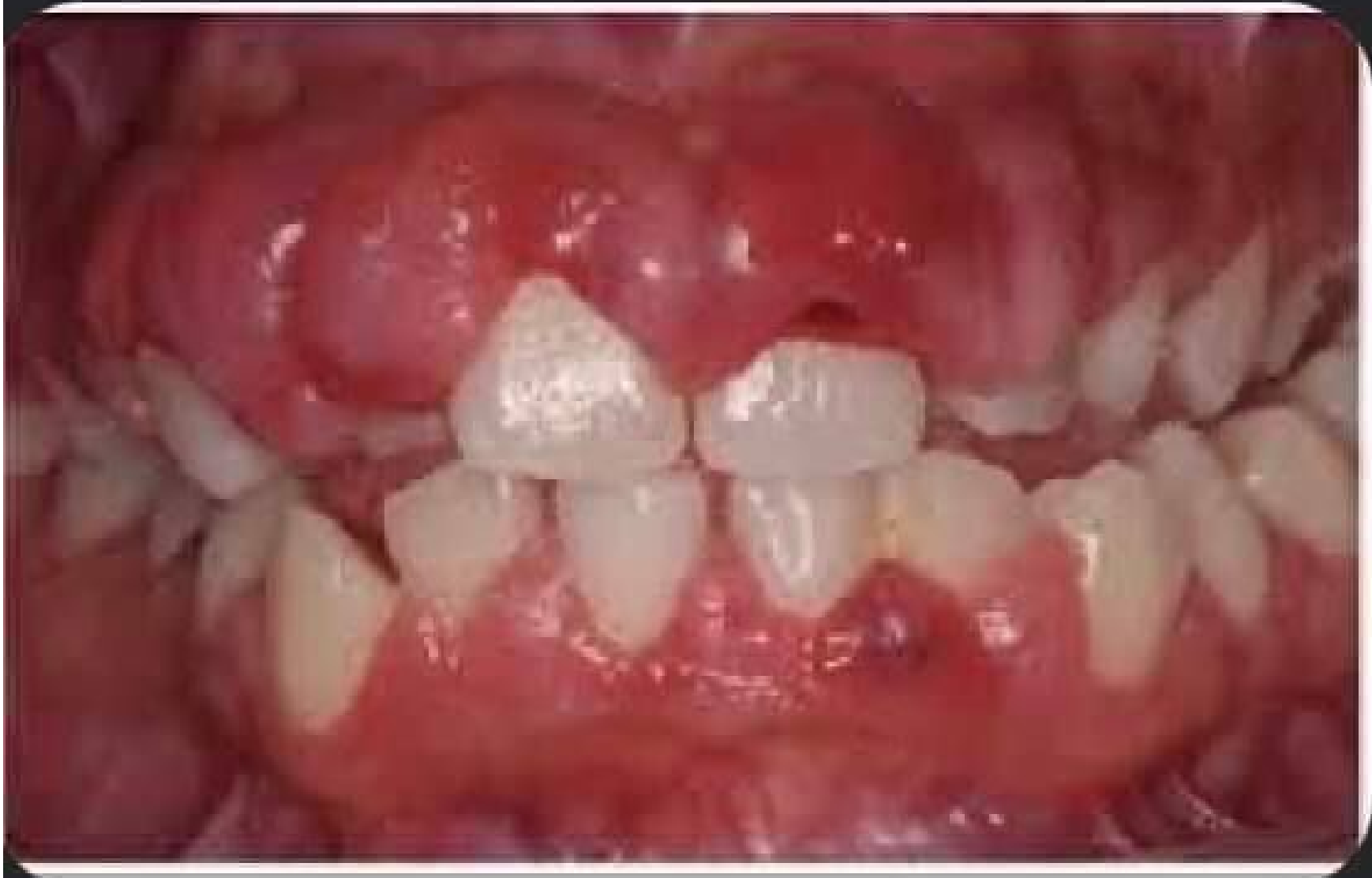

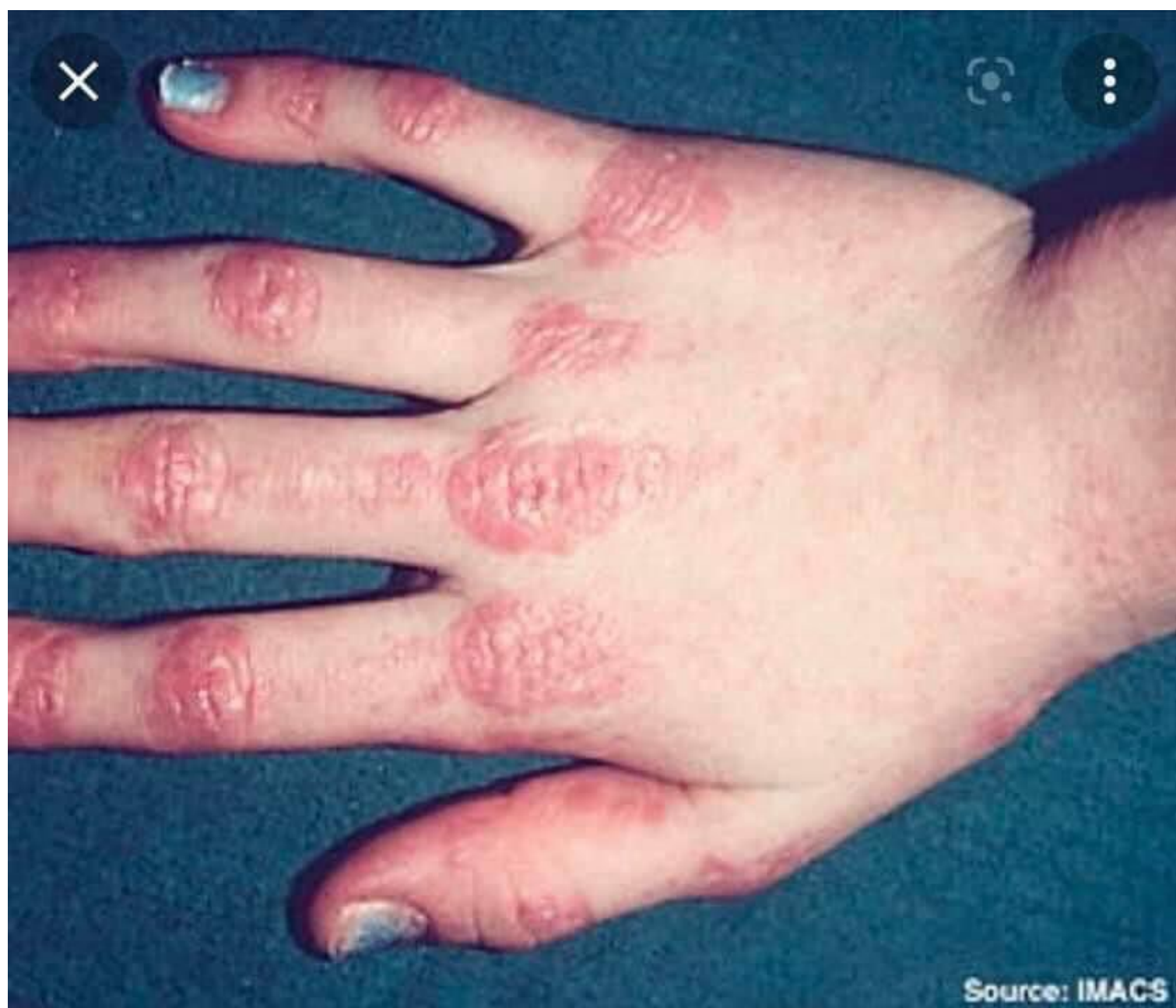

W Wikipedia

Dermatomyositis - Wikipedia

Visit



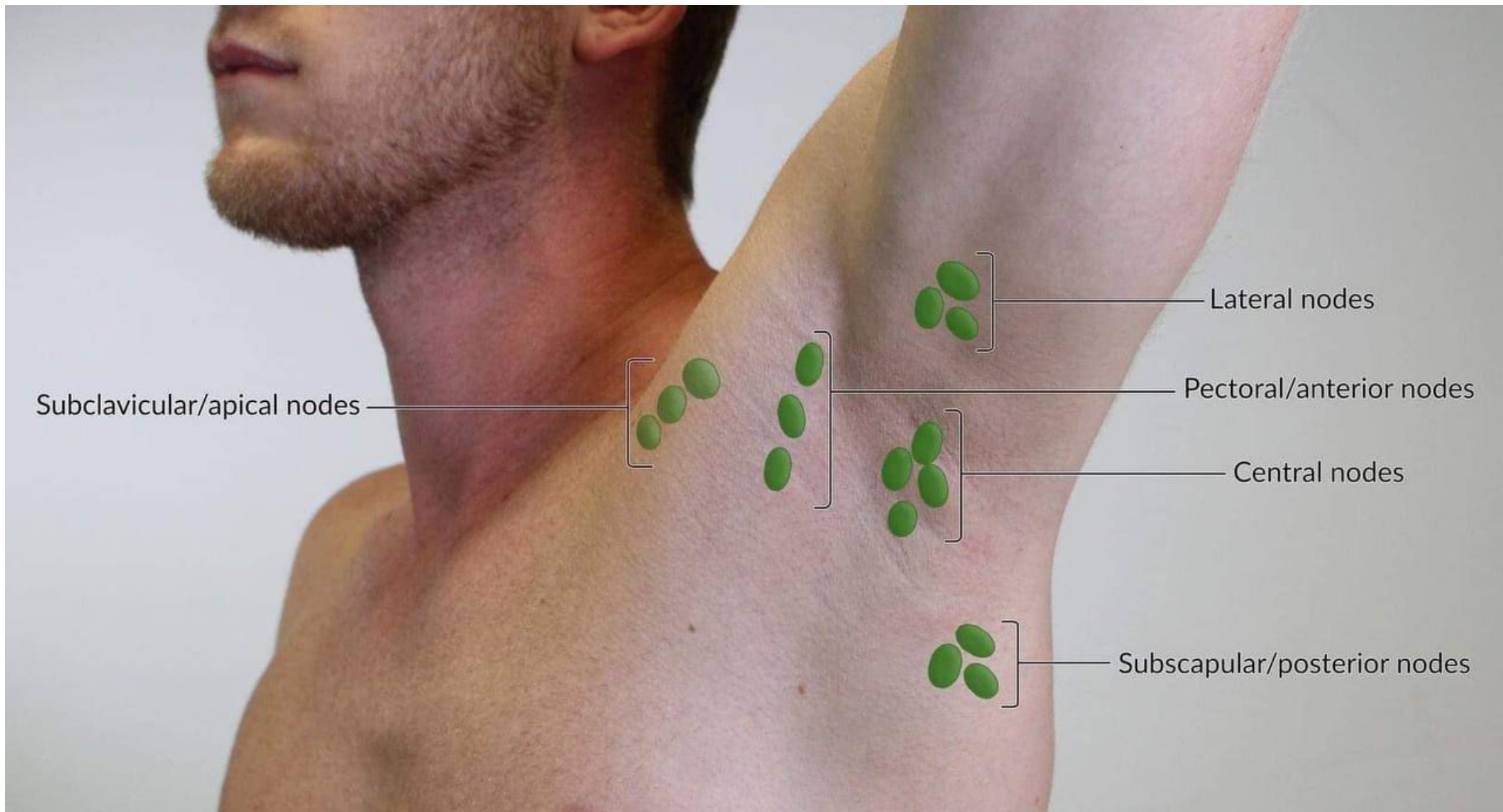

Pulsus paradoxus



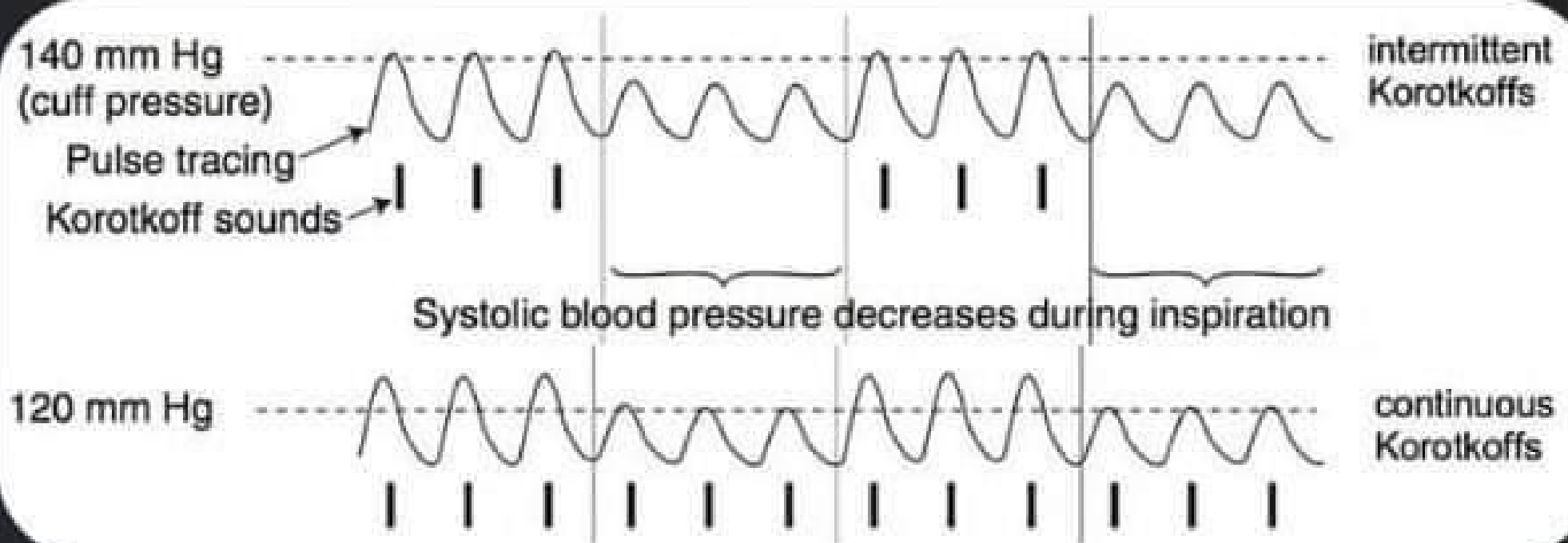

Indirect Inguinal hernia caused by patent process vaginalis

3w Like Reply

Axillary LN+ Neck LN

الجدول تاع تأثير الادوية عال RES موجود بما كلاود

كل انواع ال Erythema اجو

ادوية بتعمل gynaeecomastia

Level of bilirubin in Jaundice

Grey turner

Lab Qs:

- 1) Result reporting : post analytical
- 2) 65-75 % of errors : pre analytical
- 3) CBC: purple cap
- 4) Test on fasting state : TG



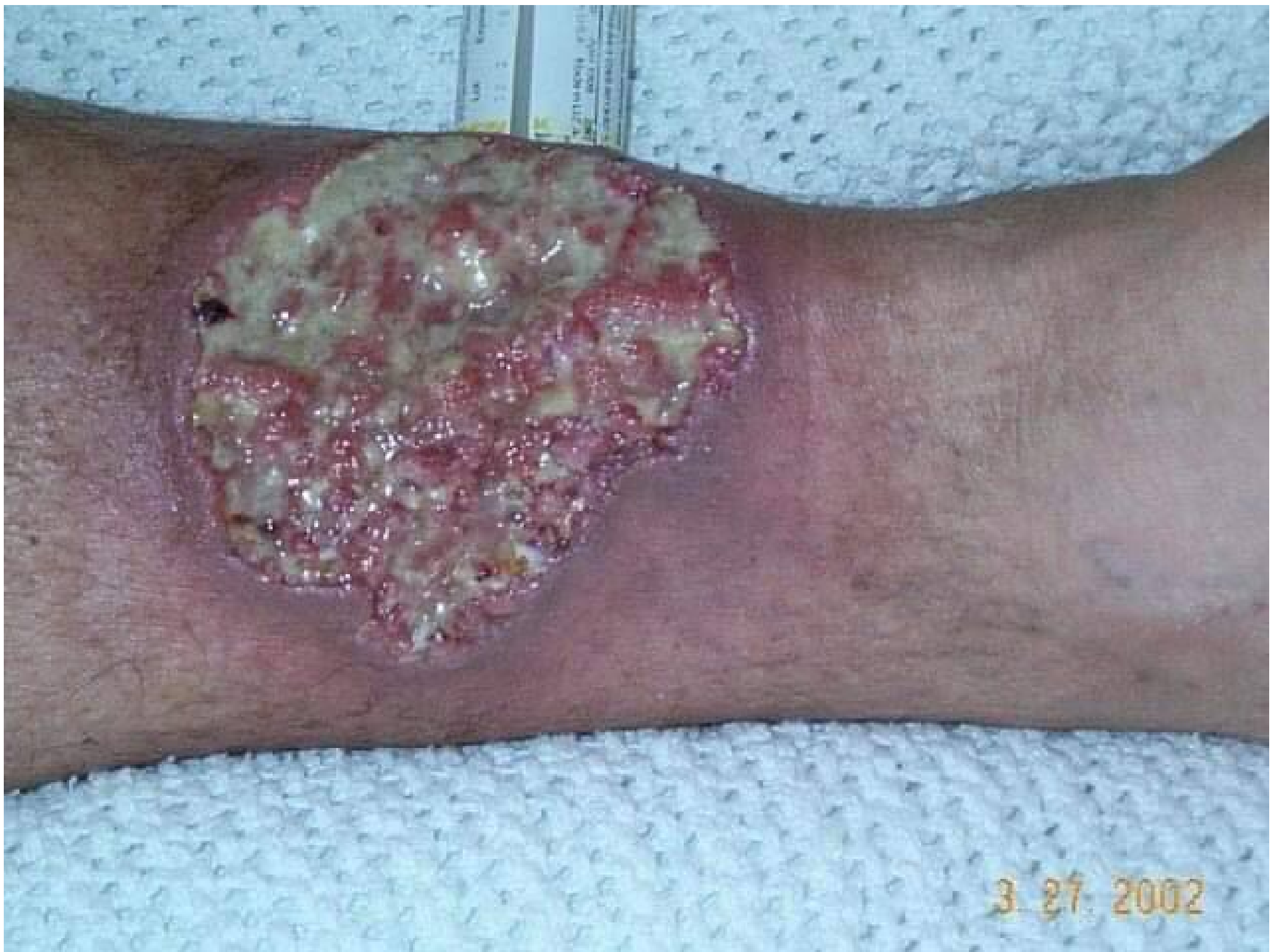

Hernia:

Lateral to inf.epigastric : Indirect inguinal hernia

Medial to it : direct from inguinal triangle

Dermatomyocytis picture

Axillary and neck lymph nodes

Drugs effect on respiratory

Blue grey face i think due to amiodarone

Finger clubbing due to which cell
(fibroblast, erythrocyte, platelet,)

Drugs causes gynocomastia

except(spironolactone, cimitidine,
digoxin, amytriptalin)

Hernia lateral and medial to inferior
epigastric artery

Jaundice appear at which level of
bilirubin

Picture: oral ulcer with anemia and
kidney failure: SLE and discoid rash

Pictures of erythema nodosum,
erythema margiantum

Case: i think diastolic murmur, pressure
140/54: aortic regurgitation



amiodarone face

All

Images

Videos

News

E

Images



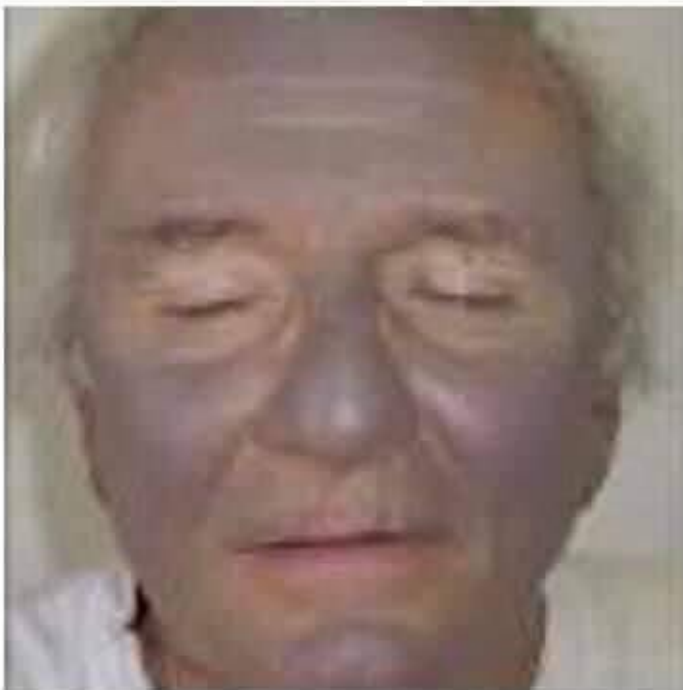

اتوقع اجت هاي

All cause this except: cellulitis, wegener
granulomatosis, وکمان خیارین



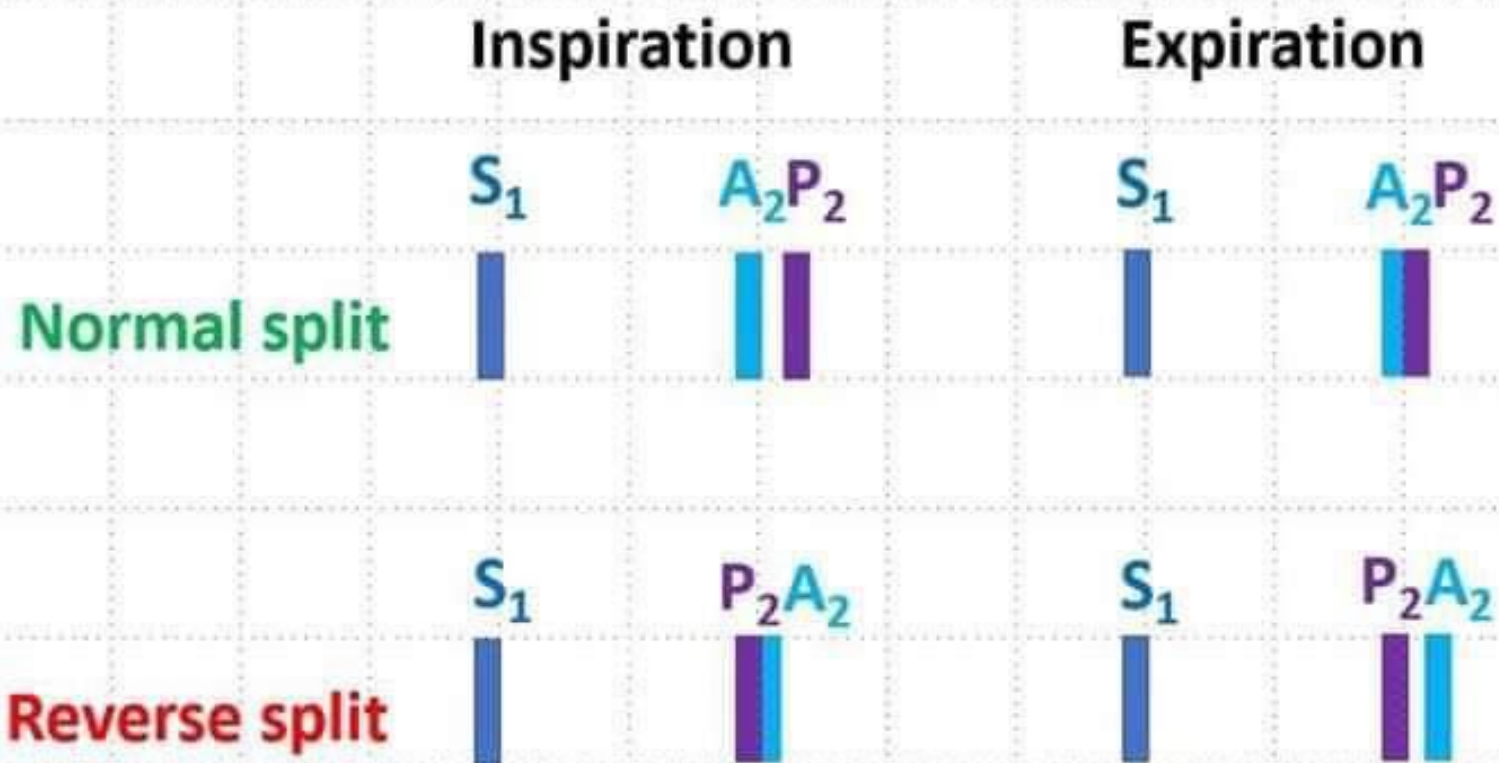

Diagram of paradoxical (reverse) split of second heart sound

KEY FACT:

65–75 % of all errors in the testing process are

Pre-analytical



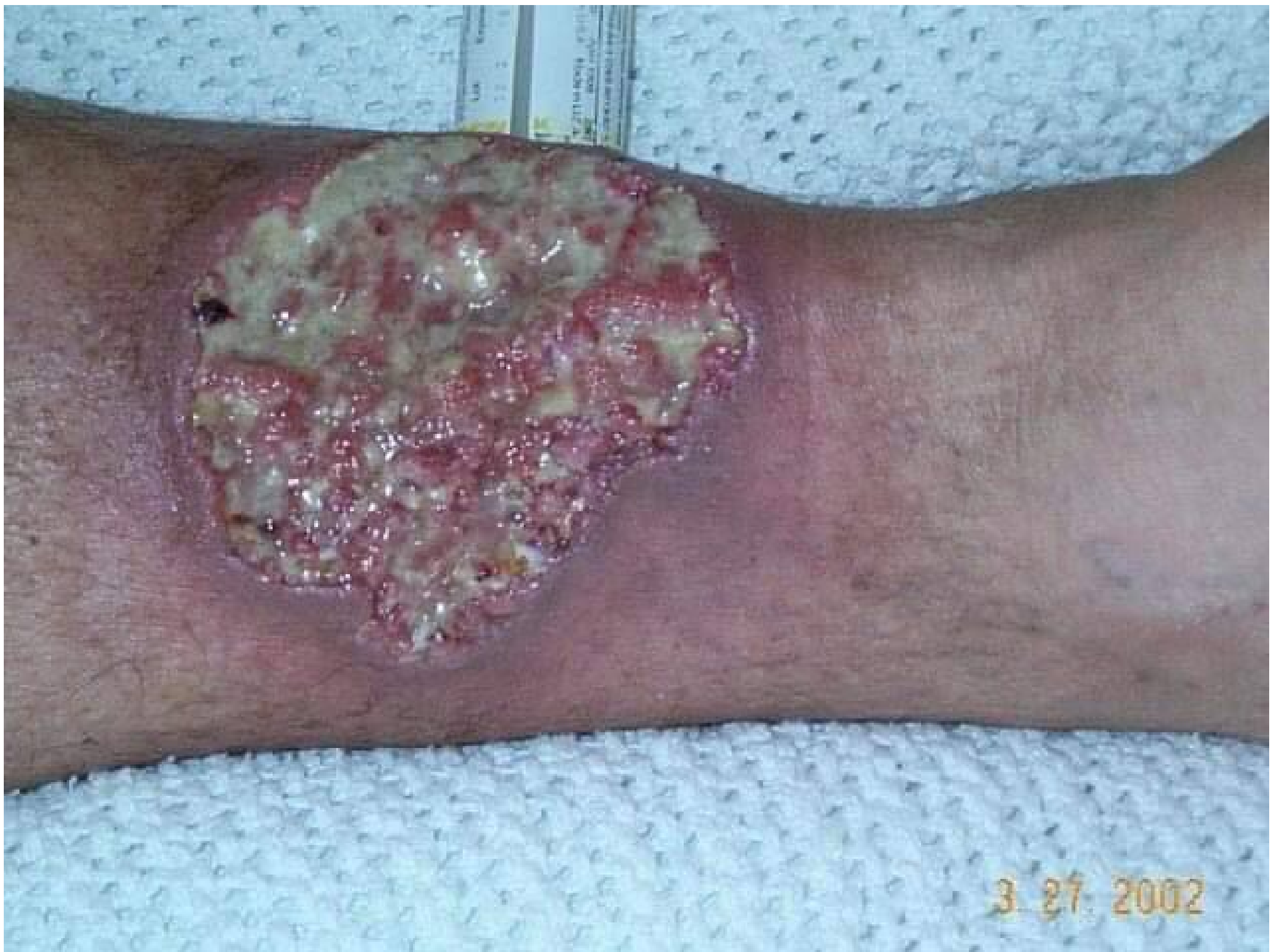

KEY FACT:

65–75 % of all errors in the testing process are

Pre-analytical

Triglycerides level obtained in fasting state

3w Like Reply

COPD does not cause clubbing

3w Like Reply

COPD does not cause clubbing

3w Like Reply

صورة ل psoas sign

صورة ل

Pectus excavatum

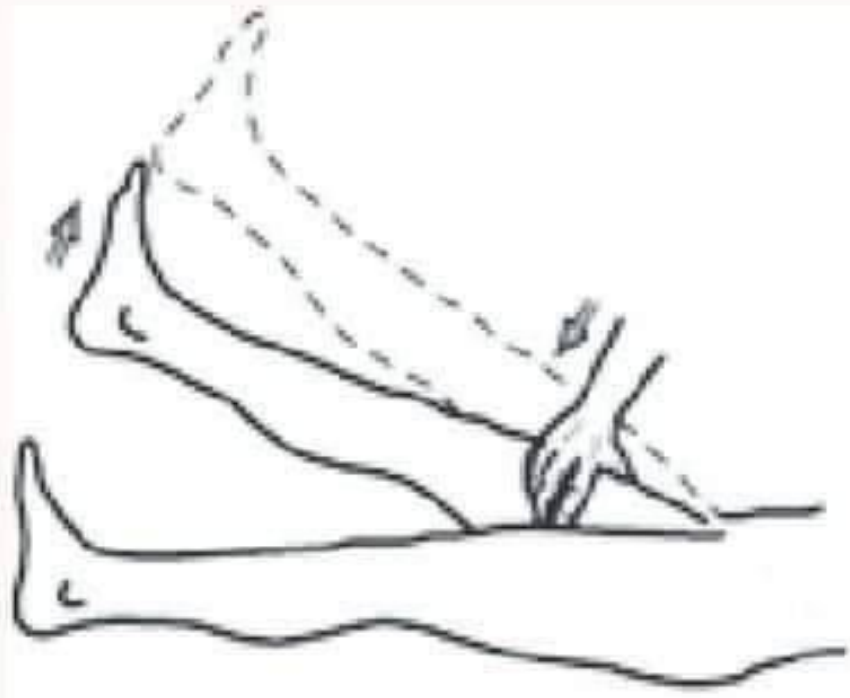

A. Iliopsoas test



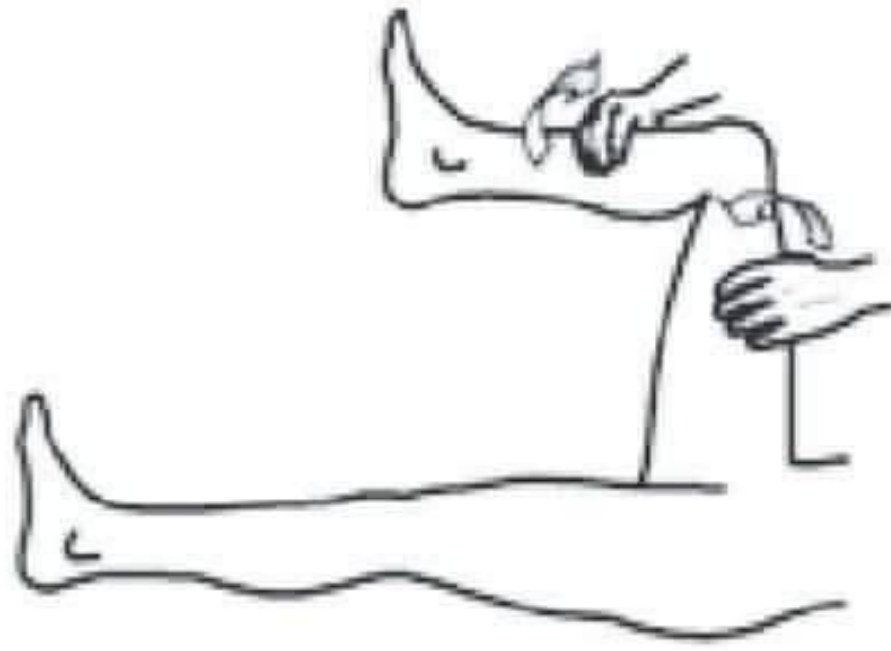

B. Obturator test

Source: LeBlond RF, DeGowin RL, Brown DD: *DeGowin's Diagnostic Examination*,



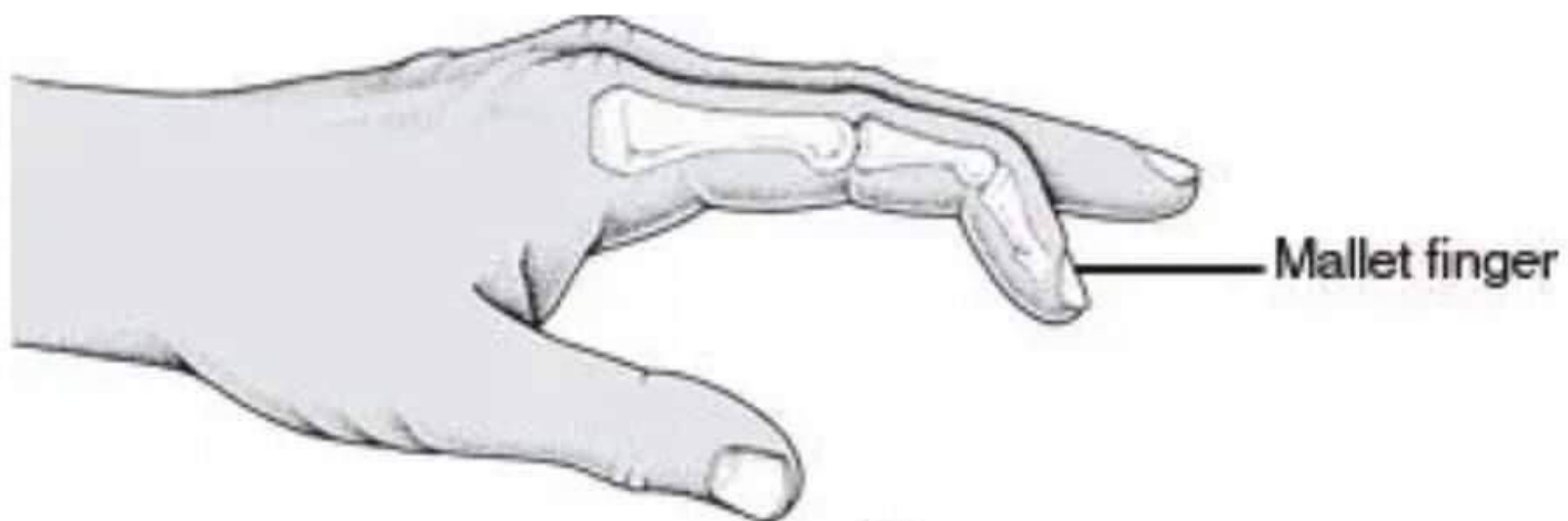

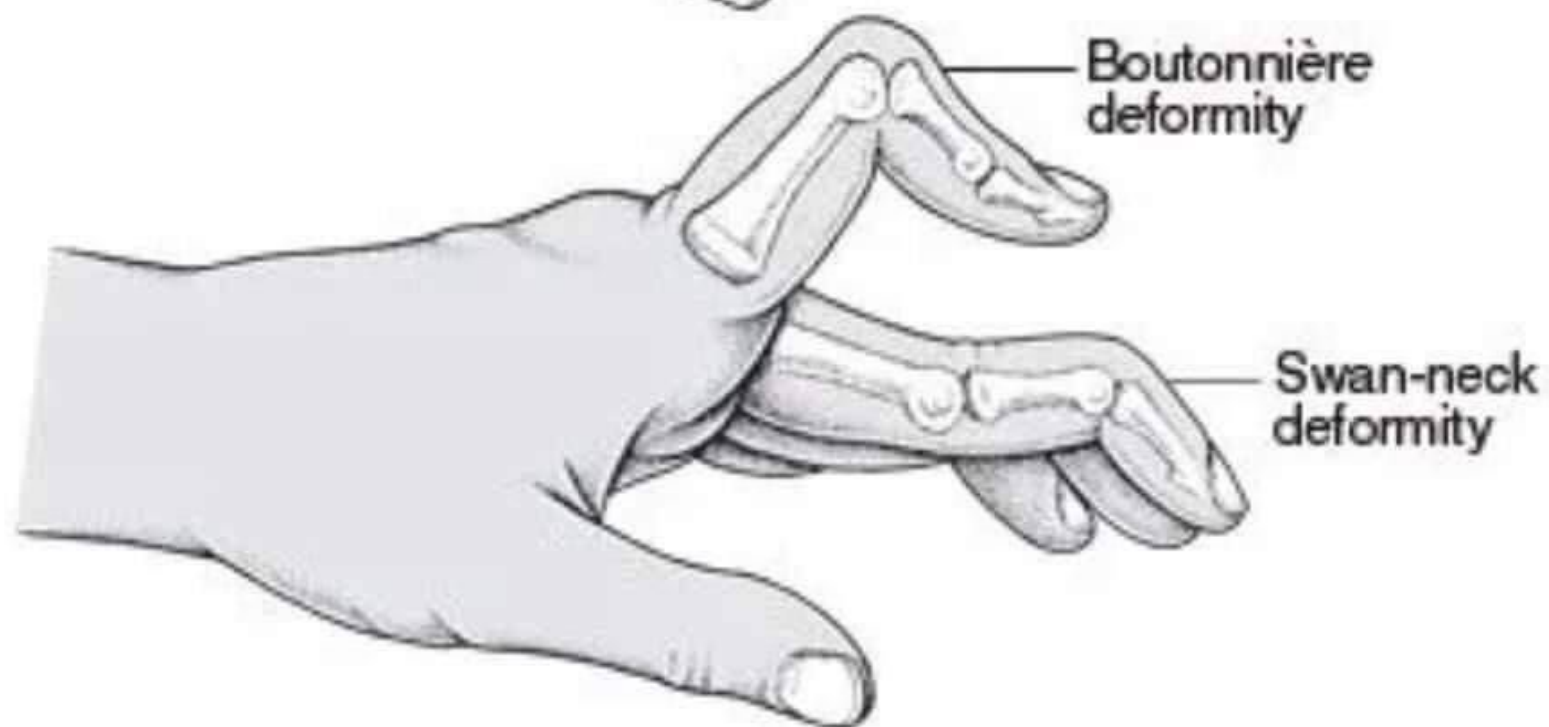

صورة ل psoas sign

صورة ل

Pectus excavatum

Discoïd rash





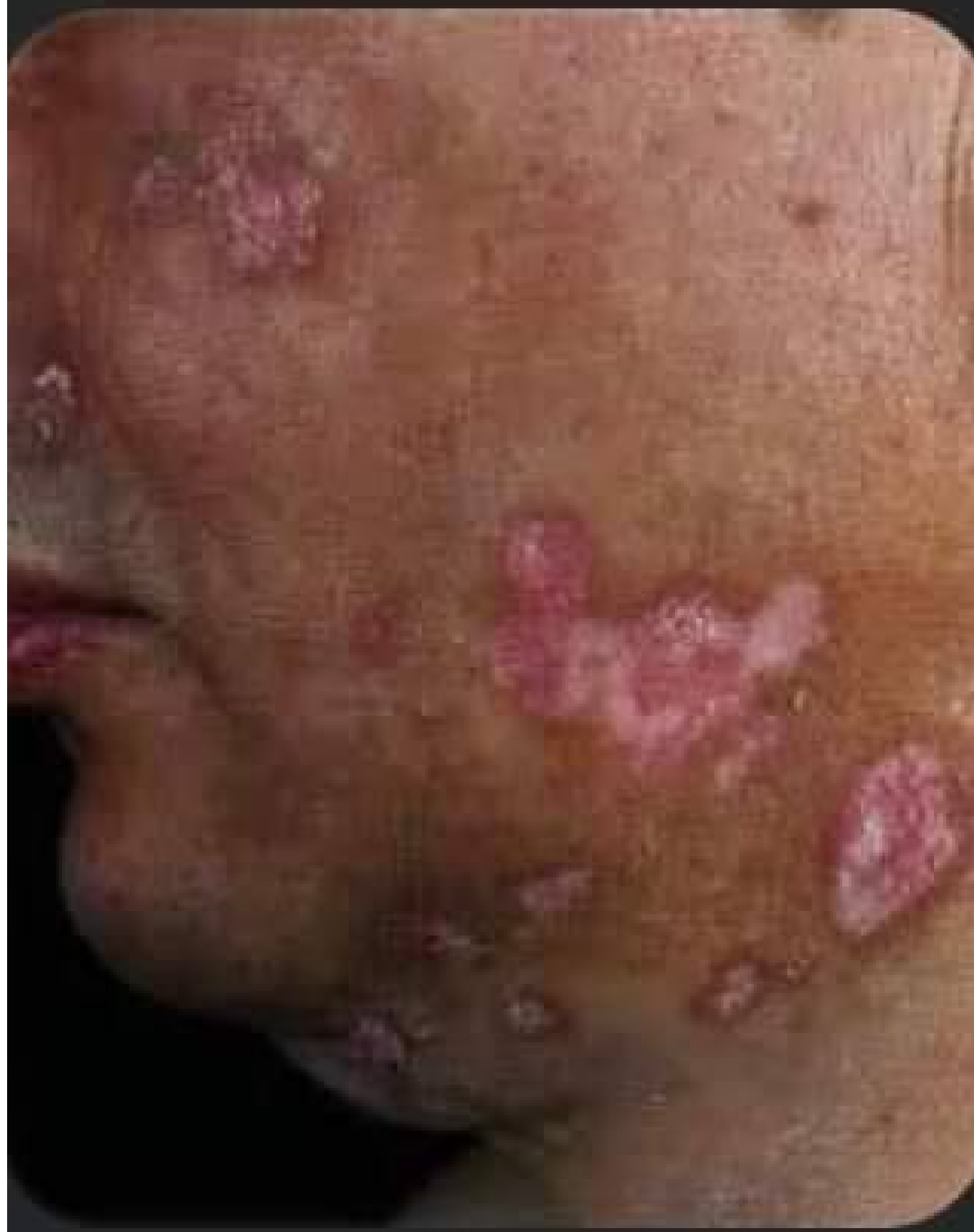

Jugular Venous Pressure (JVP) Waveform



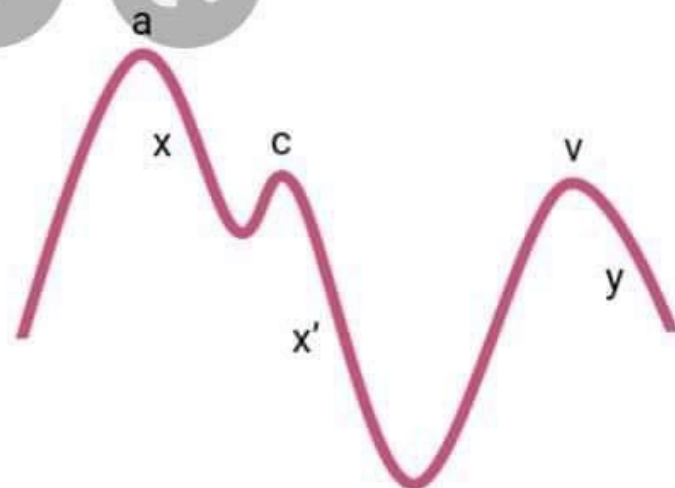

a wave - right atrial contracts; some blood is pushed back up into the internal jugular vein

x descent - relaxation of right atrium causing drop in pressure

c wave - tricuspid valve closes and right ventricle contracts

x' descent - end of right ventricular contraction creates extra space within pericardium, allowing right atrium to begin filling with blood

v wave - filling of right atrium against a closed tricuspid valve

y descent - tricuspid valve opens and blood from right atrium begins to fill the ventricles

Pathological JVP waveform

Absent a waves - atrial fibrillation

Large a waves - pulmonary hypertension, pulmonary stenosis

Cannon a waves - complete heart block, ventricular arrhythmias/ectopics

Large v waves - tricuspid regurgitation

Rise in JVP during inspiration (Kussmaul's sign) - constrictive pericarditis

Right upper lobe collapse



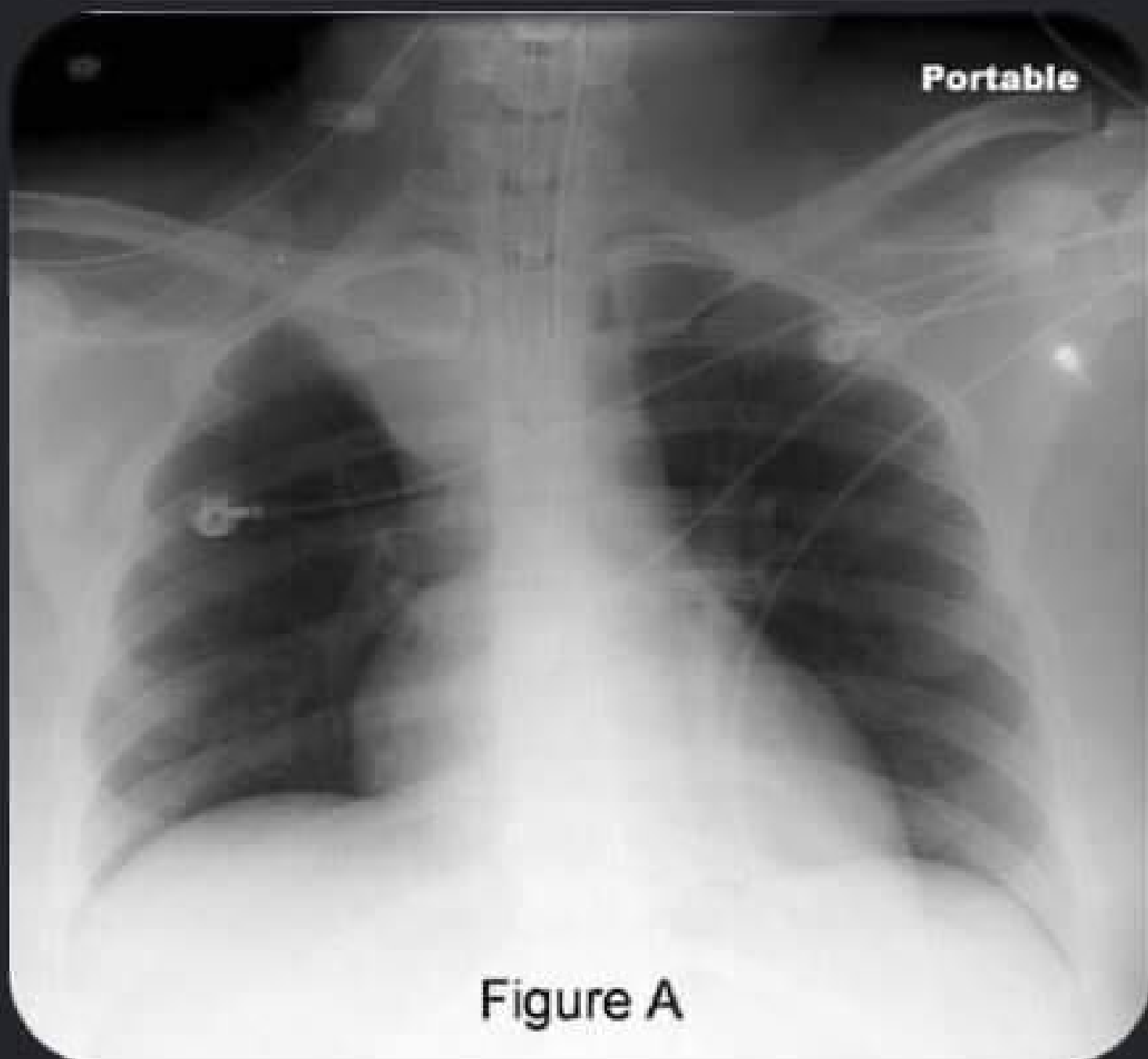

Dermatitis Herpetiformis



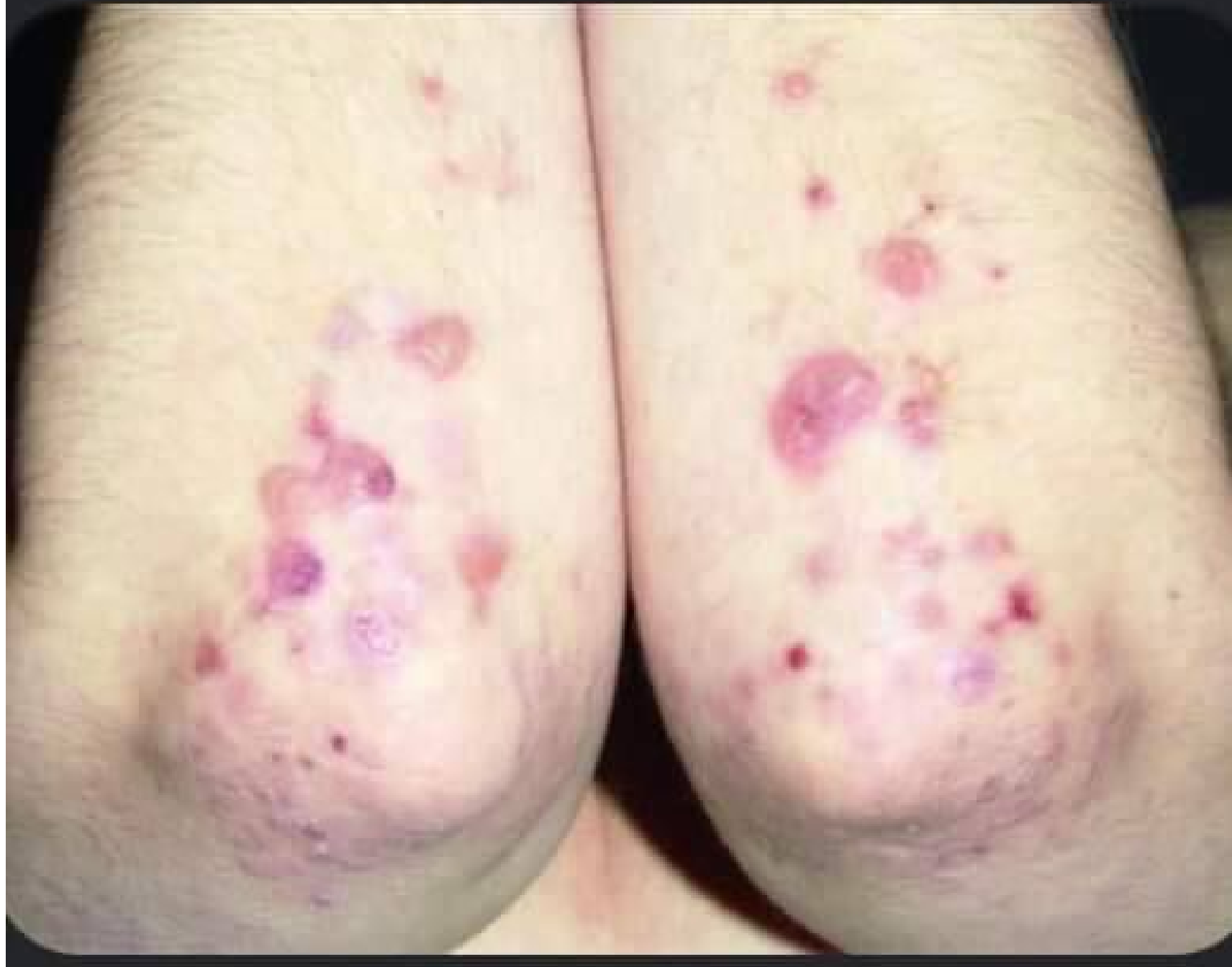

Right upper lobe collapse



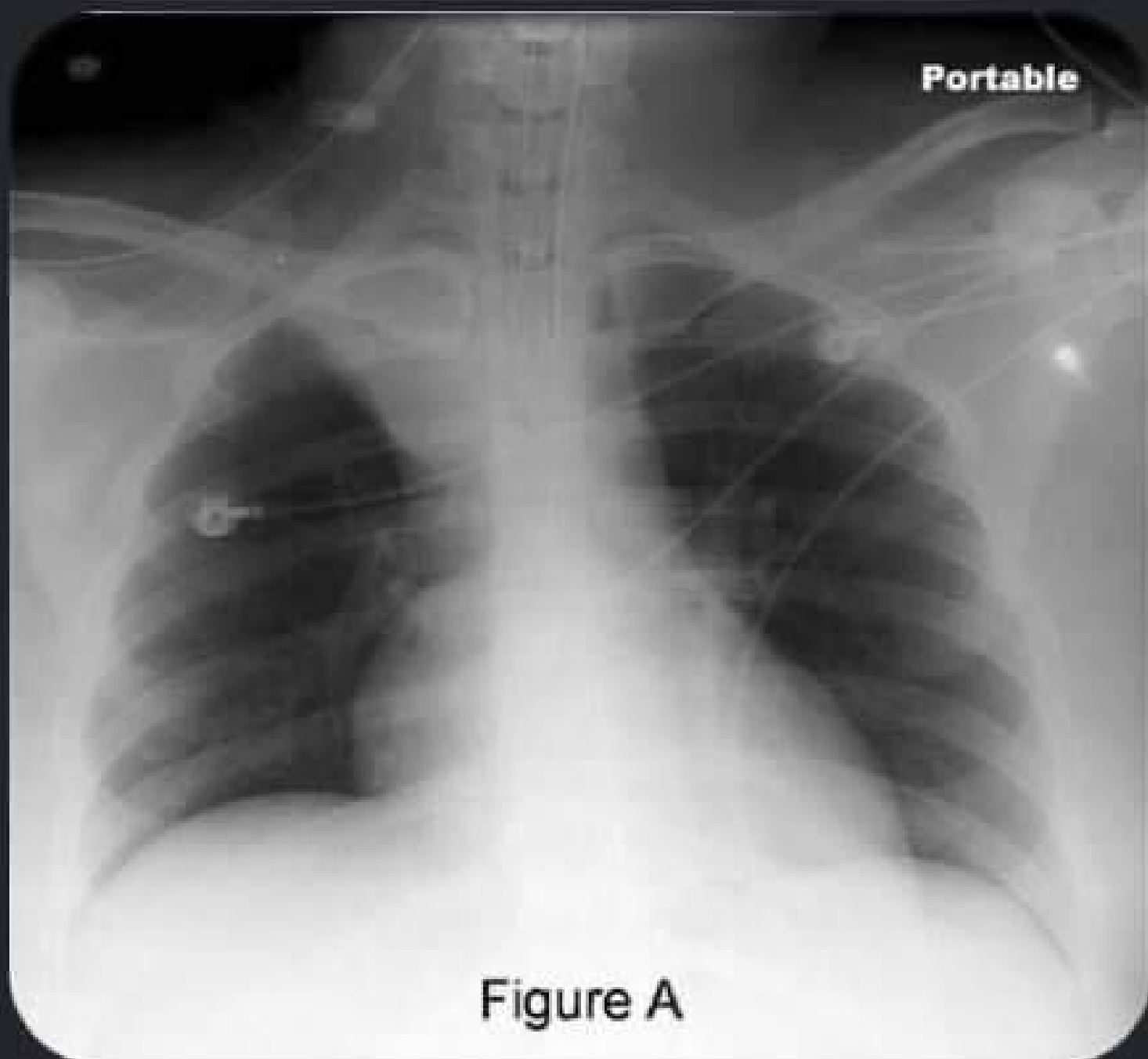

Sarcoidosis



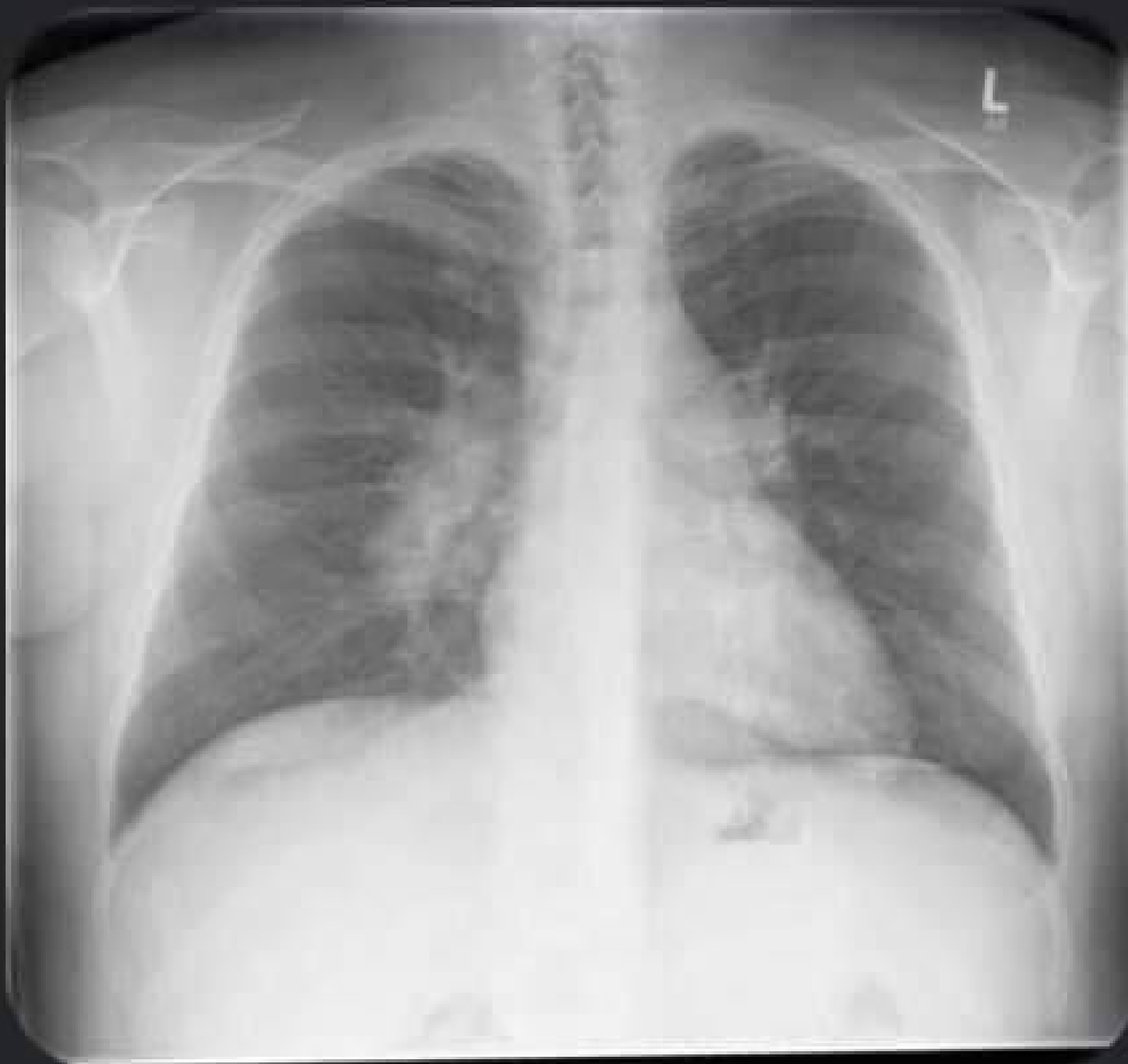

inflammatory breast cancer

3w

Like

Reply

SLE



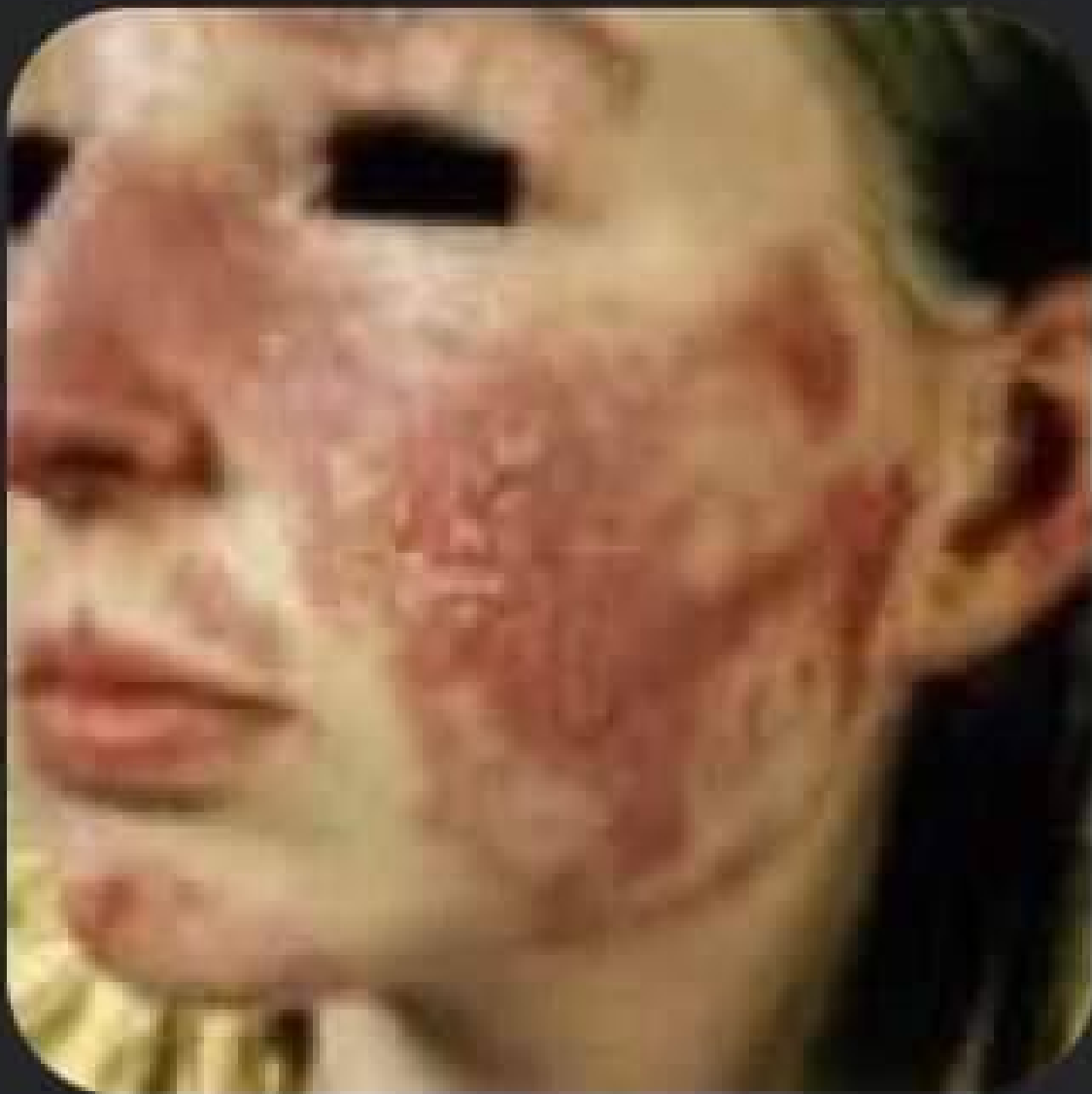

Addison disease



Koilonychia



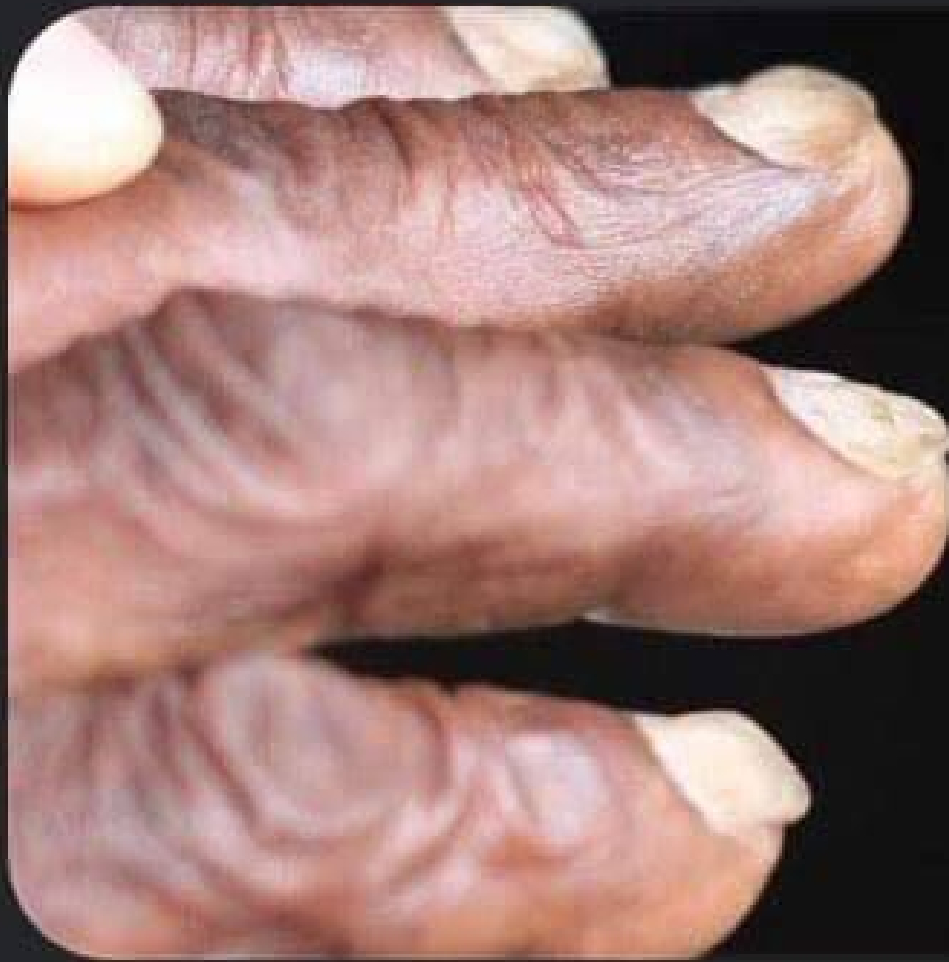

causes of hepatomegaly except
Leukemias ,SLE,
Amyloidosis ,Sarcoidosis

Pulmonary effusion in percussion is stony dullness

3w Like Reply

في سؤال عن splinter hemorrhages
cause except

Truma, infective endocarditis, HF

وكممان خيار

Corrugated drain



Respiratory problems caused by drugs :

1) NSAIDs—>

bronchoconstriction

2) ACEI—> cough

3) Nitrofurantoin—> pleural effusion

4) Estrogen—> pulmonary

5) Benzodiazepines—> respiratory depression

Folys catheter



A 6-year-old boy is brought to the physician by his mother because of a 3-month history of episodic chest pain and shortness of breath on exertion. He is at the 99th percentile for height and 40th percentile for weight. Examination shows a high-arched palate, long and slender upper extremities, and elbows and knees that can be hyperextended. Cardiac examination shows a grade 2/6 late systolic, crescendo murmur with a midsystolic click. The murmur is most likely to be heard best over which of the following labeled areas?

3w Like Reply

Area F





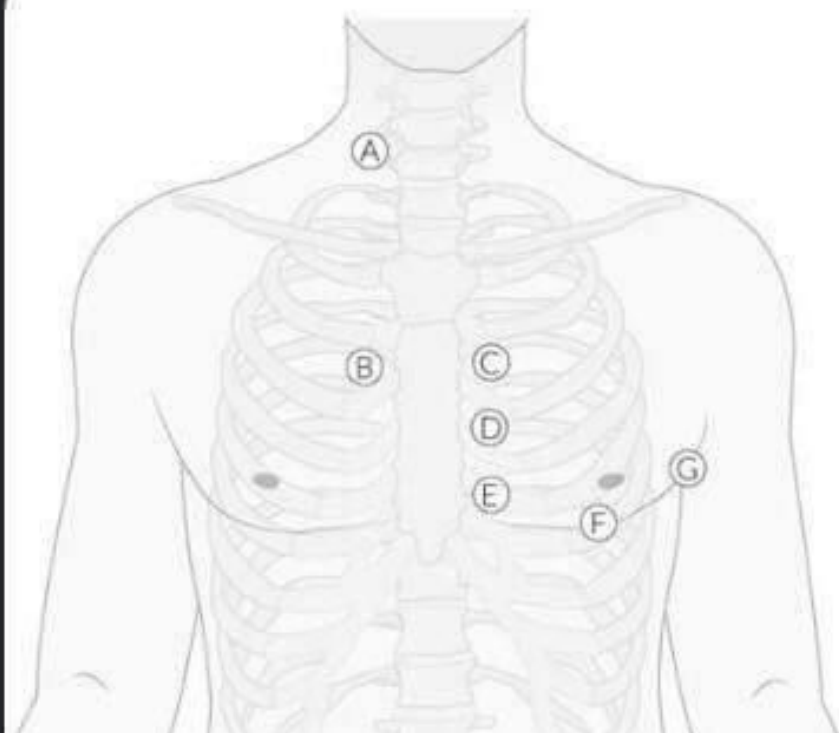

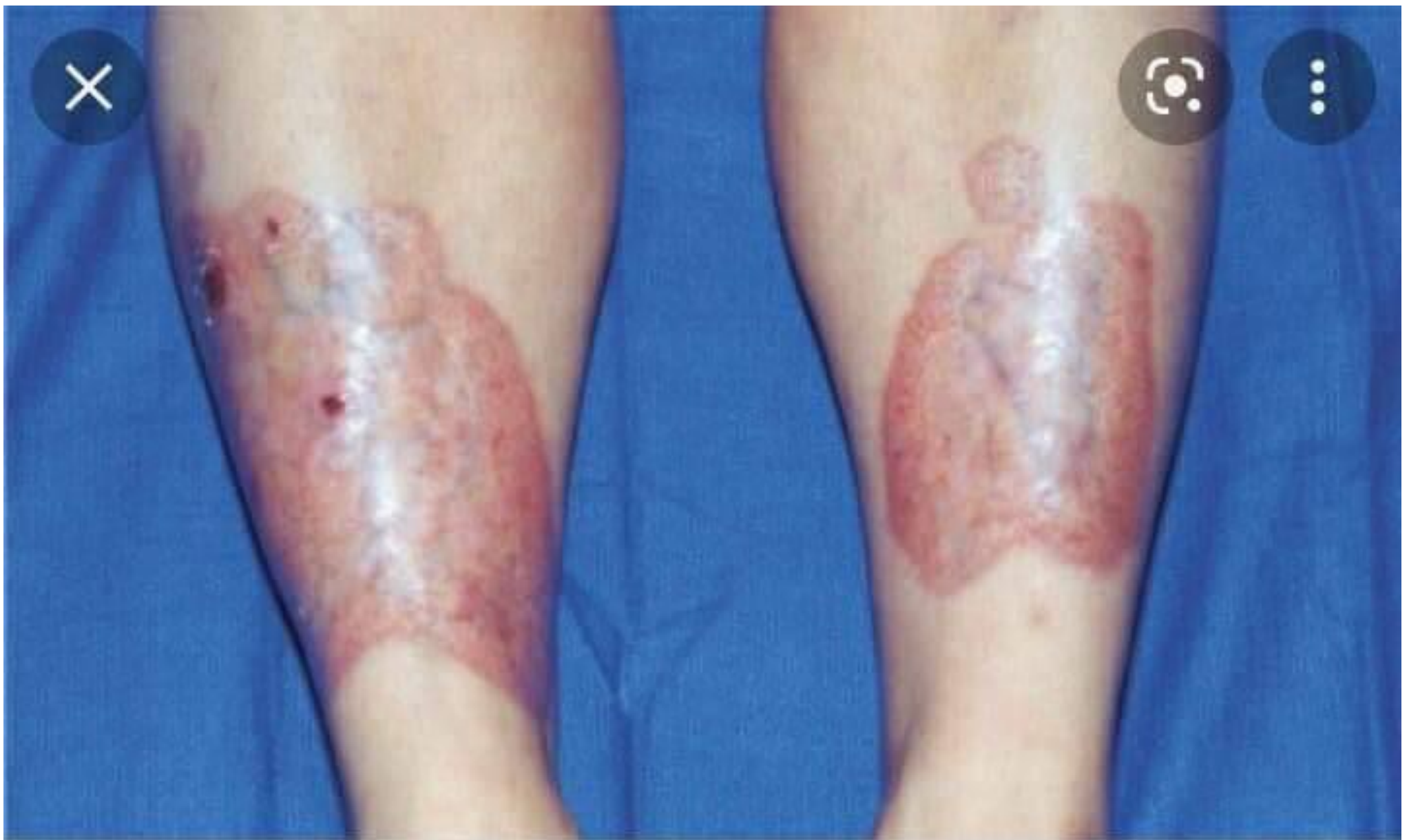

L The Lancet

Necrobiosis lipoidica diabetorum - The

Visit

وہای جوابہا estrogen





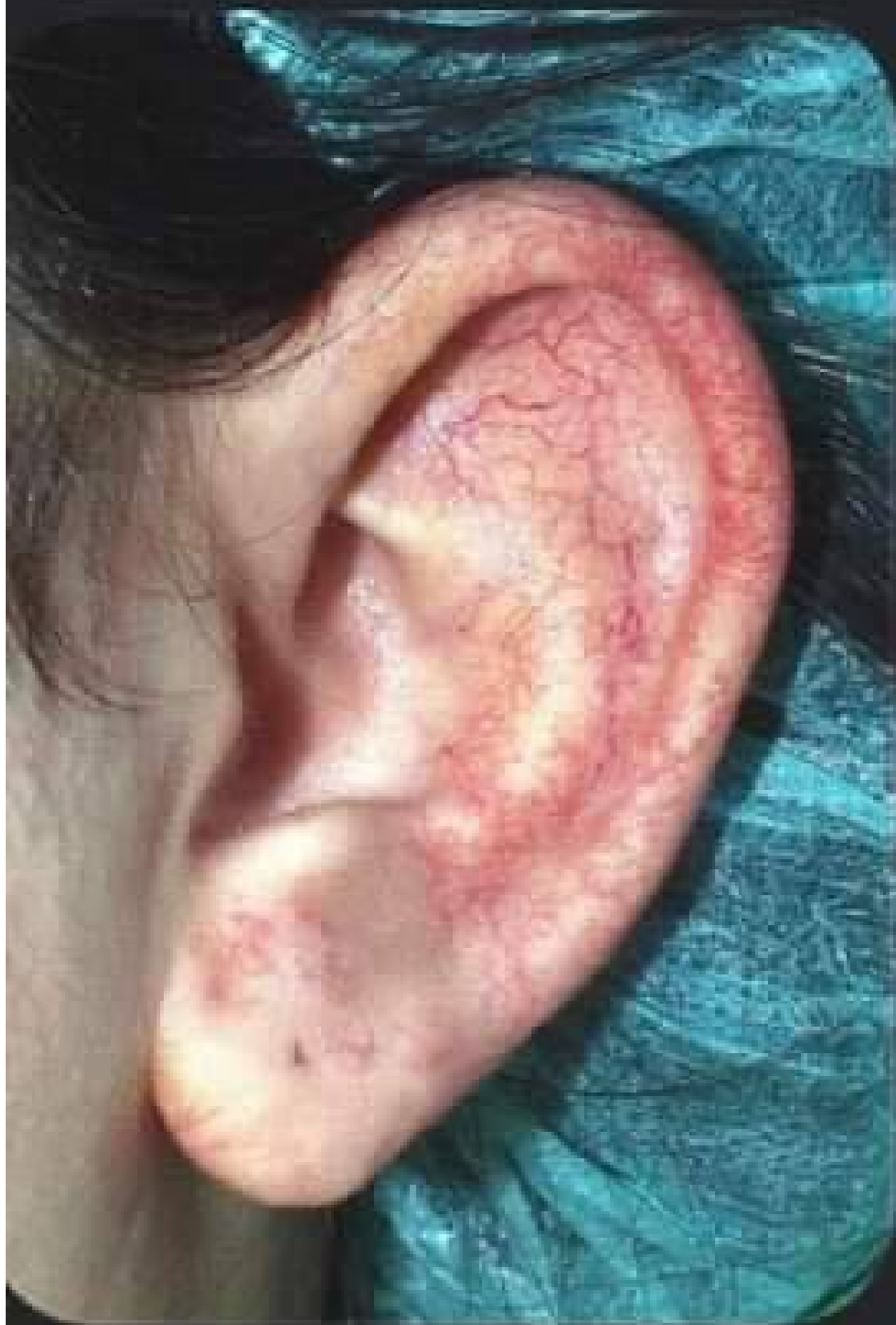

كوتרת >



1)pt presented with fatigue ,recurrent tachycardia, what is the name of sign كانت صورة kilonychia

(2 صورة necrobiosis lipodica diabetorum

3)pt presented with hyperglycemia, central obesity, and skin changes what is most likely diagnosis? صورة cushing syndrom

4)x-ray heart failiure

5)all of these can cause bilateral edema except:

✓ a-DVT

b-IVC obstruction

c-hypoproteinemia

d-heart failure

6)pt presented to the office complaining of palpations, heat intolerance, eye pain with movement.what is likely diagnosis? Graves disease

3/1

سؤال 7



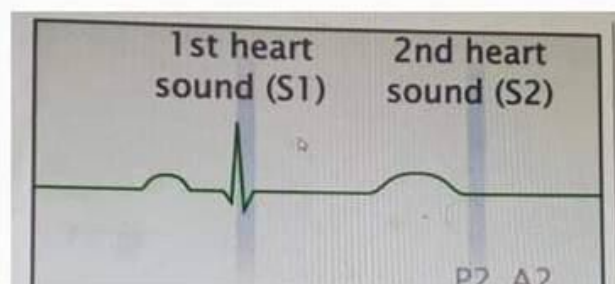

15▼



سؤال 7
LBBB



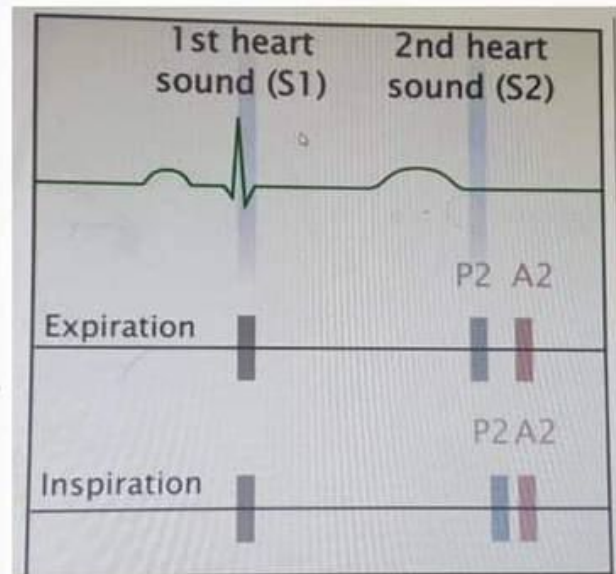

8)pt presented with sudden onset pain
كان صورة gout

9)all of the following are considered cause of this presentation except
a)SLE b) IBS c)celulitis d) wegner granulomatosis



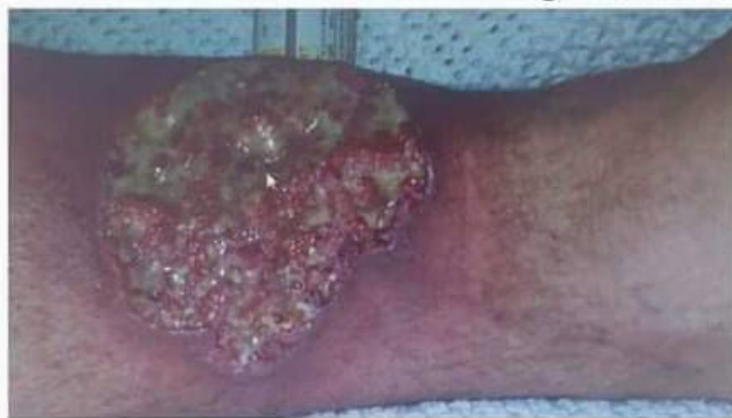

3/2

10)pt presented with hyponatremia, hyperkalemia, and hypotension--diagnosis
addison disease صورة

11) amidarone side effect

Mohammad Ibrahim

Kayser fleischer Wilson disease

Cause of clubbing is ~~platelet~~ Fibroblast

Bilateral hilar adenopathy sarcoidosis



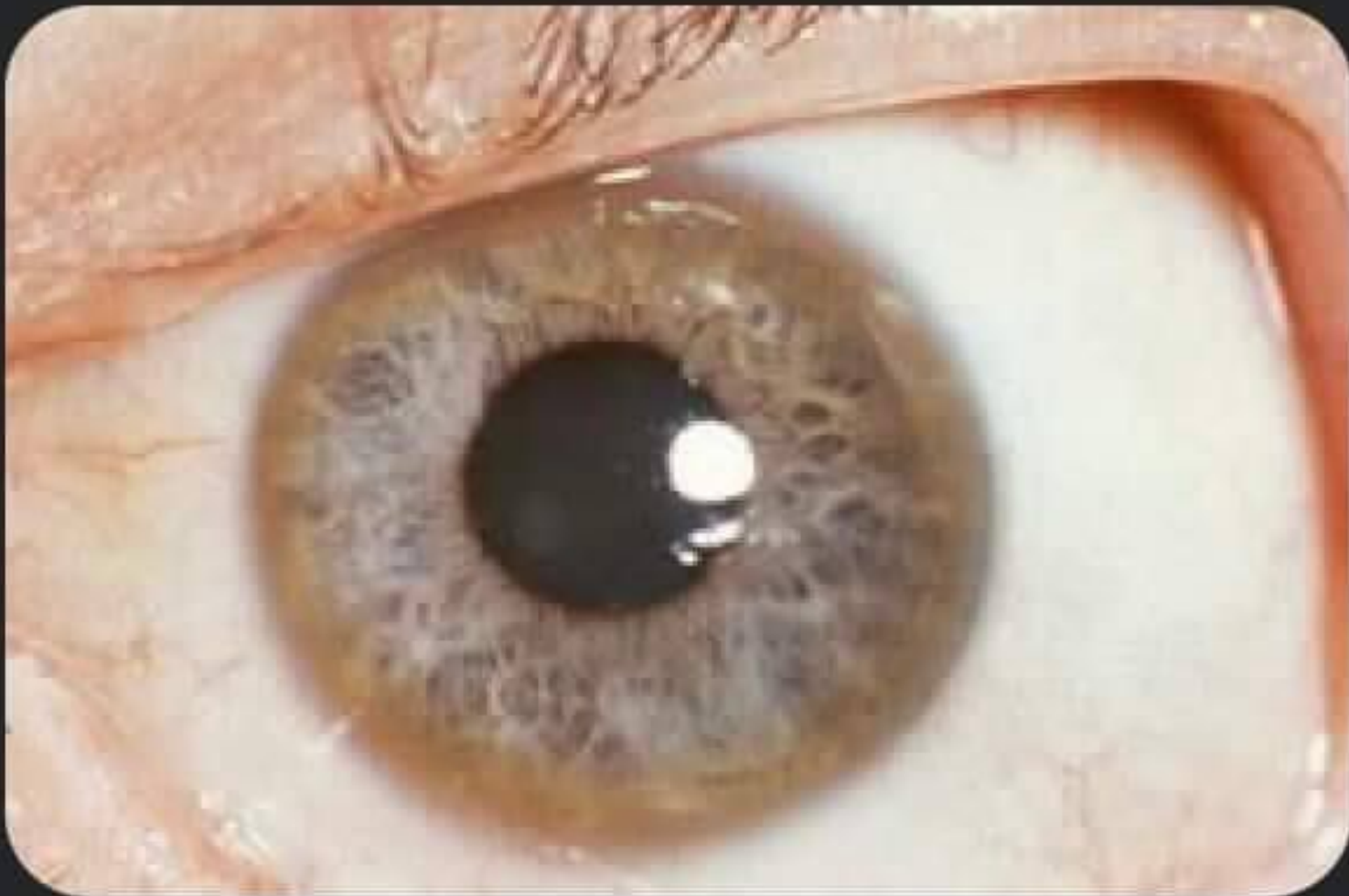

8)pt presented with sudden onset pain
gout كان صورة gout

9)all of the following are considered cause of this presentation except

- a)SLE b) IBS c)celulitis d) wegner
granulomatosis



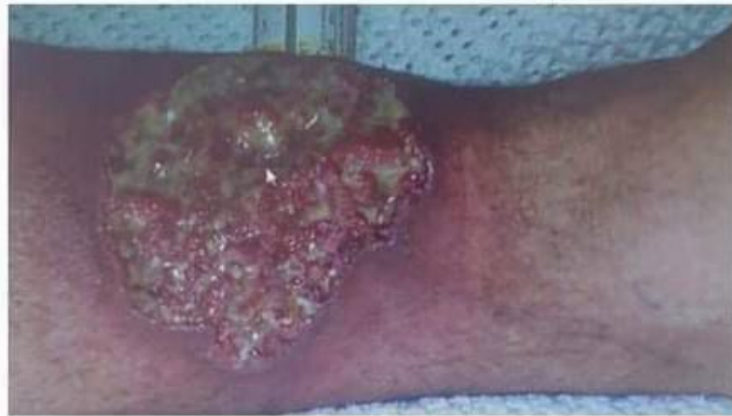

3/2

10)pt presented with hyponatremia,
hyperkalemia,and hypotention--diagnosis
addison disease صورة

11) amidarone side effect



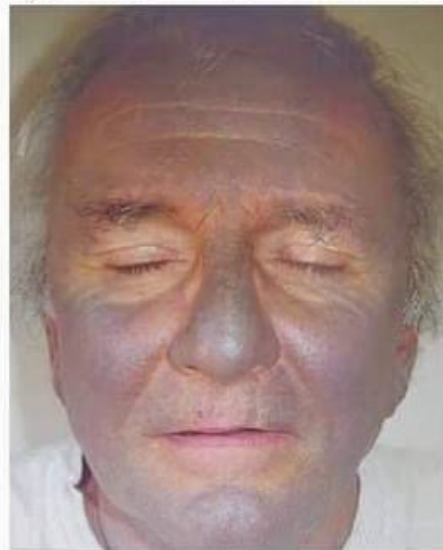

A picture of a female patient with hyponatremia and hyperkalemia:
Addison disease



NofoL [redacted]

loud S1 due to mitral stenosis

3w Like Reply

Which of the following doesn't cause splinter hm: trauma, HF, Psoriasis, endocarditis

3w Like Reply

a picture of SCC: old man with ulcer treated with acyclovir then another non healing for months



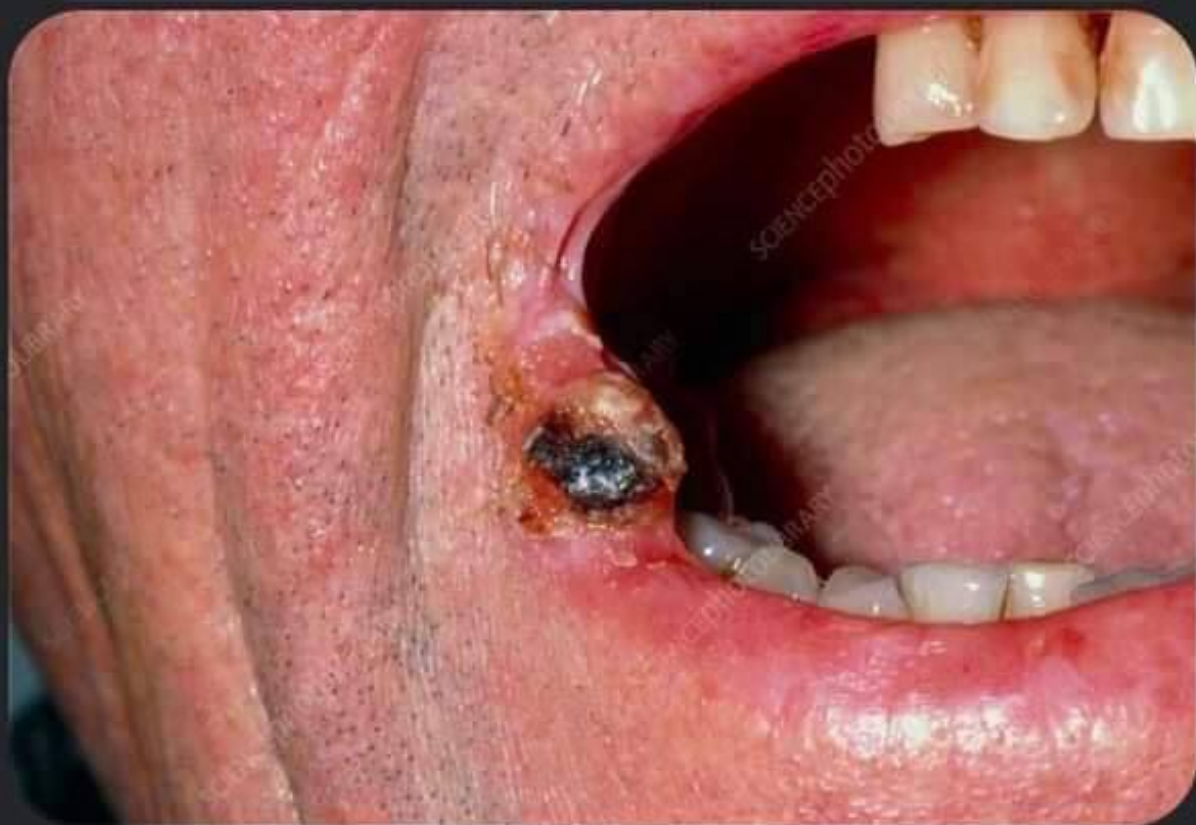

At what level of bilirubin jaundice starts to appear: 2.5-3



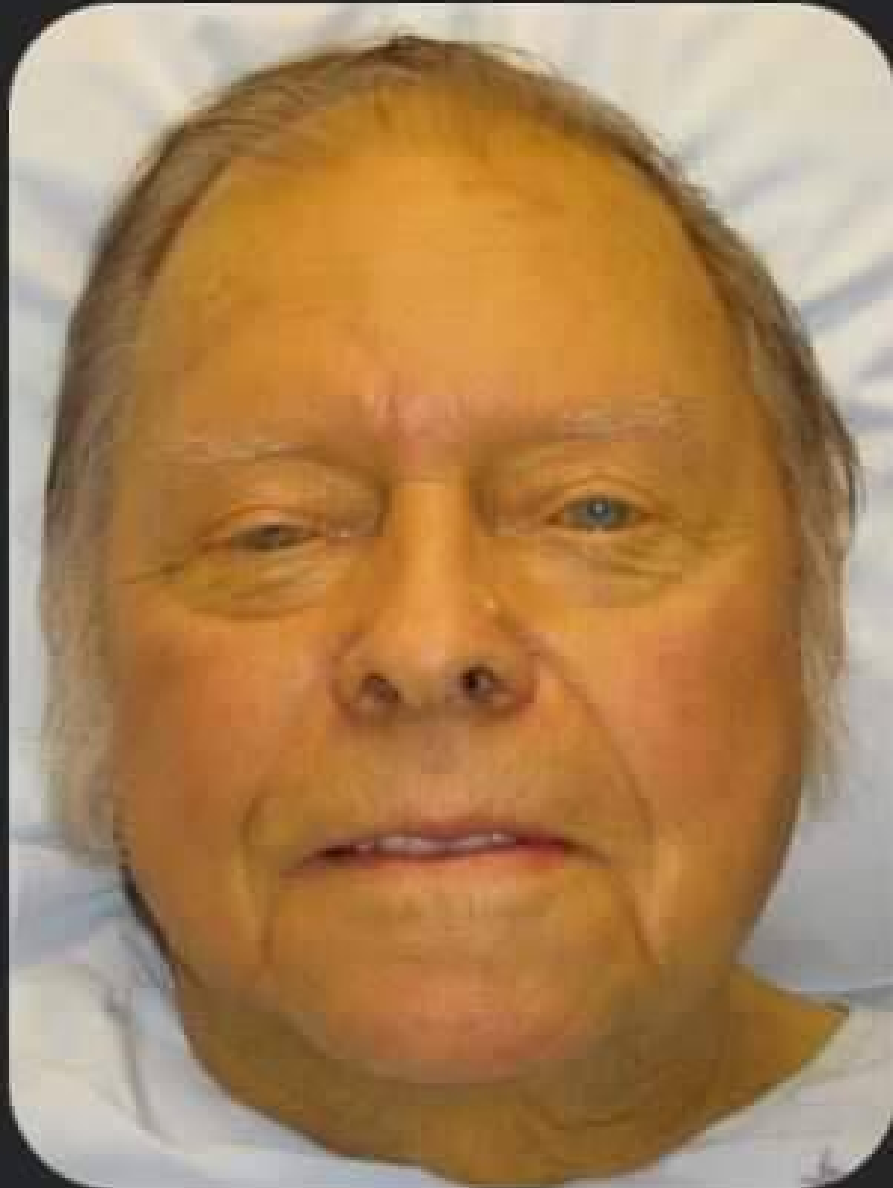

At what level of bilirubin jaundice starts to appear: 2.5-3



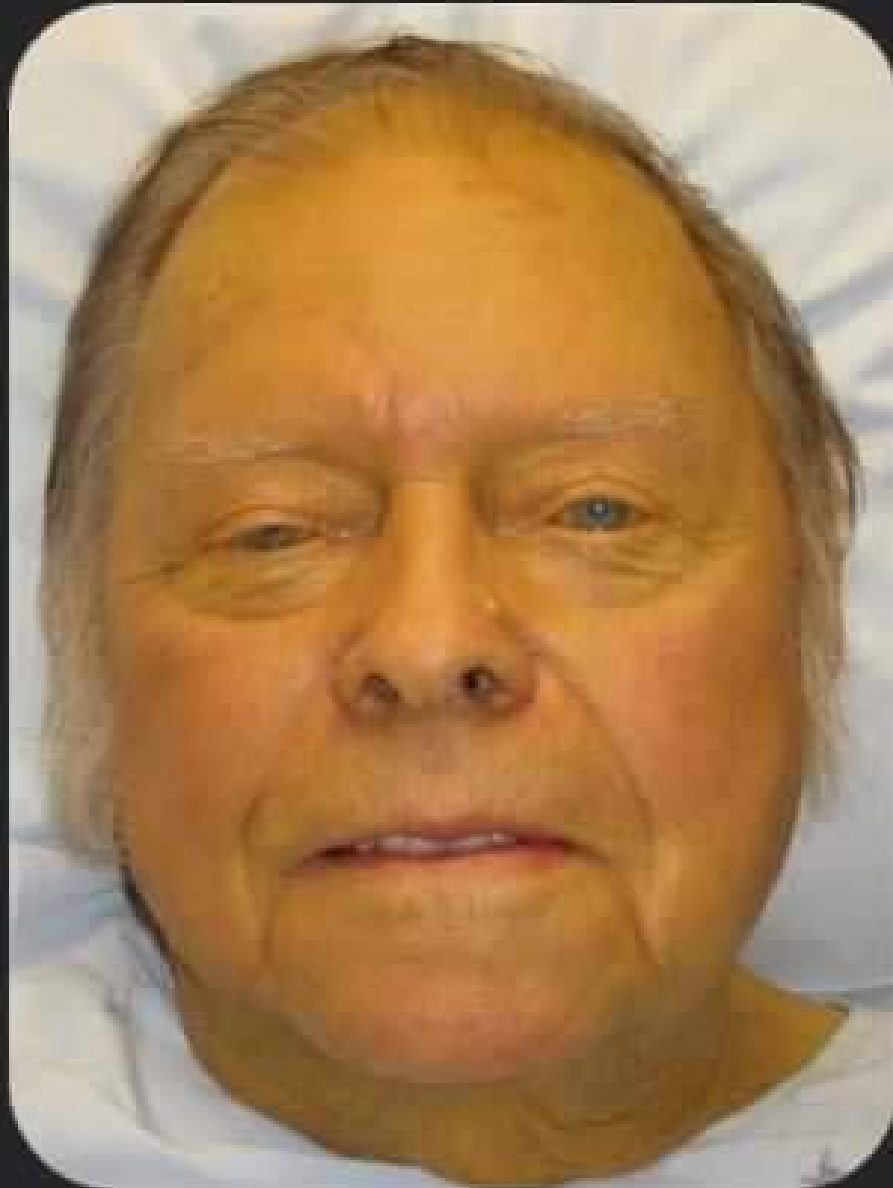

what is the dr palpating: kidney or spleen
or (other options)



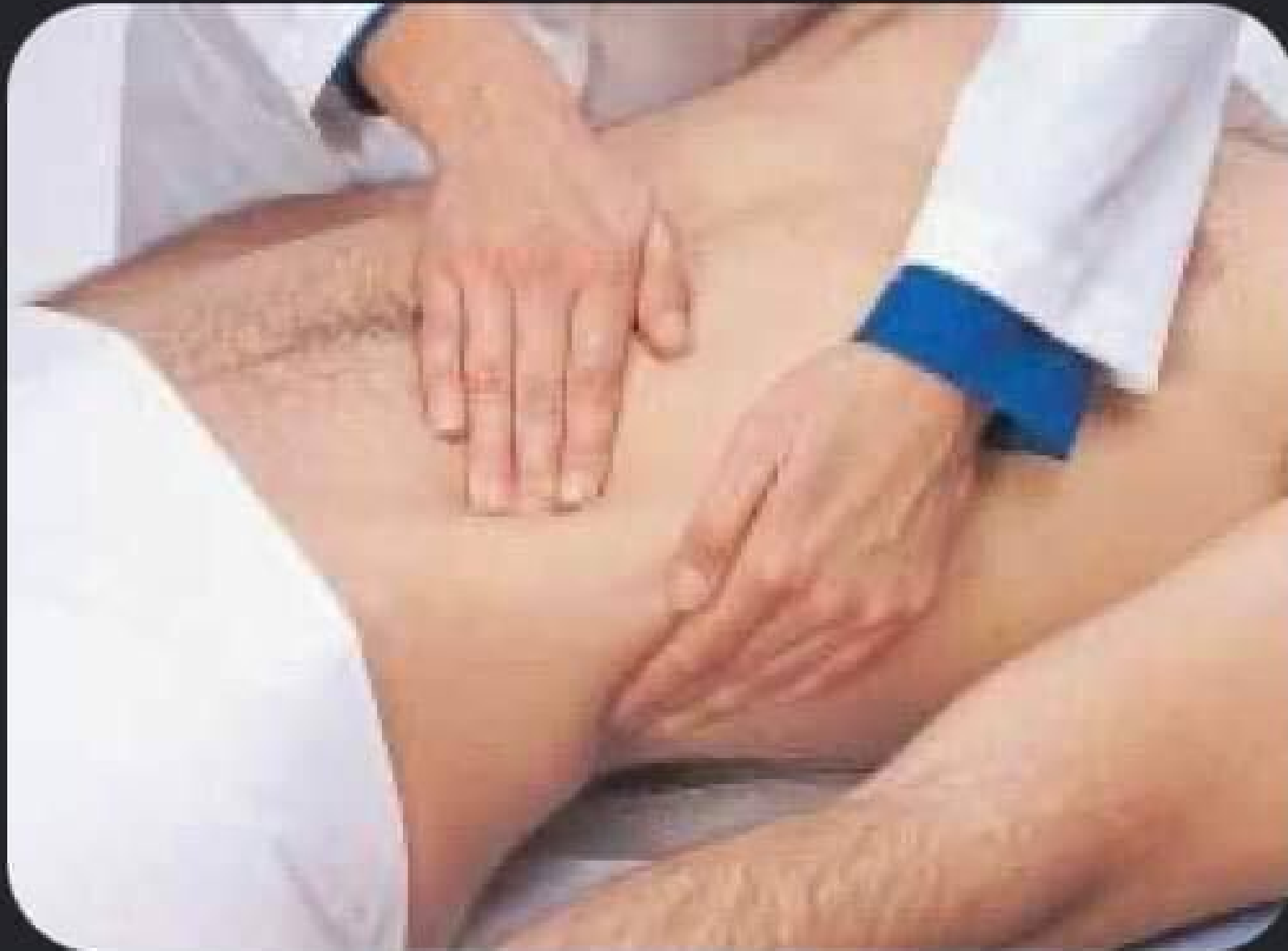

Waxy erythematous plaque with
prominent telangiectasia: necrobiosis
lipoidica



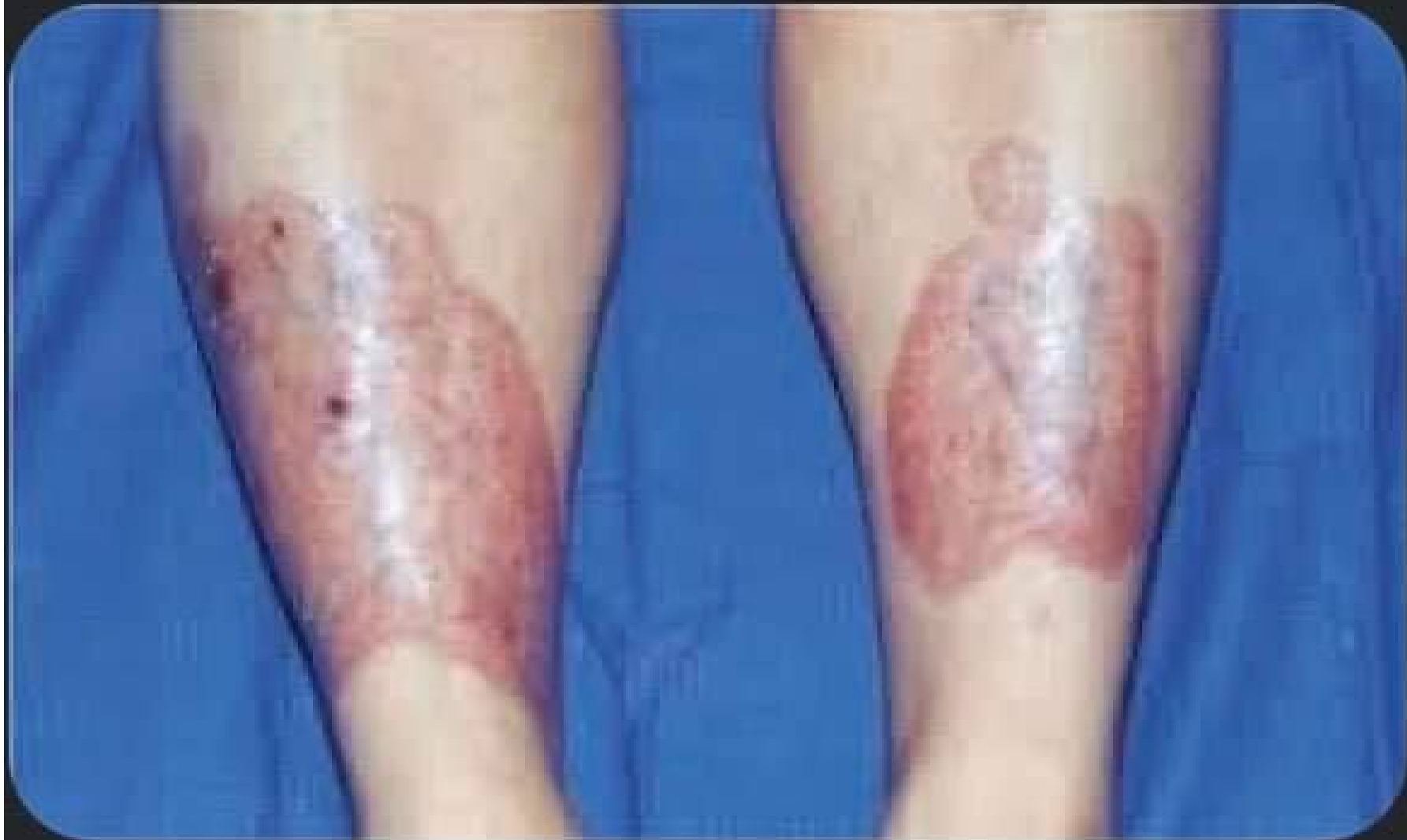

Waxy erythematous plaque with
prominent telangiectasia: necrobiosis
lipoidica



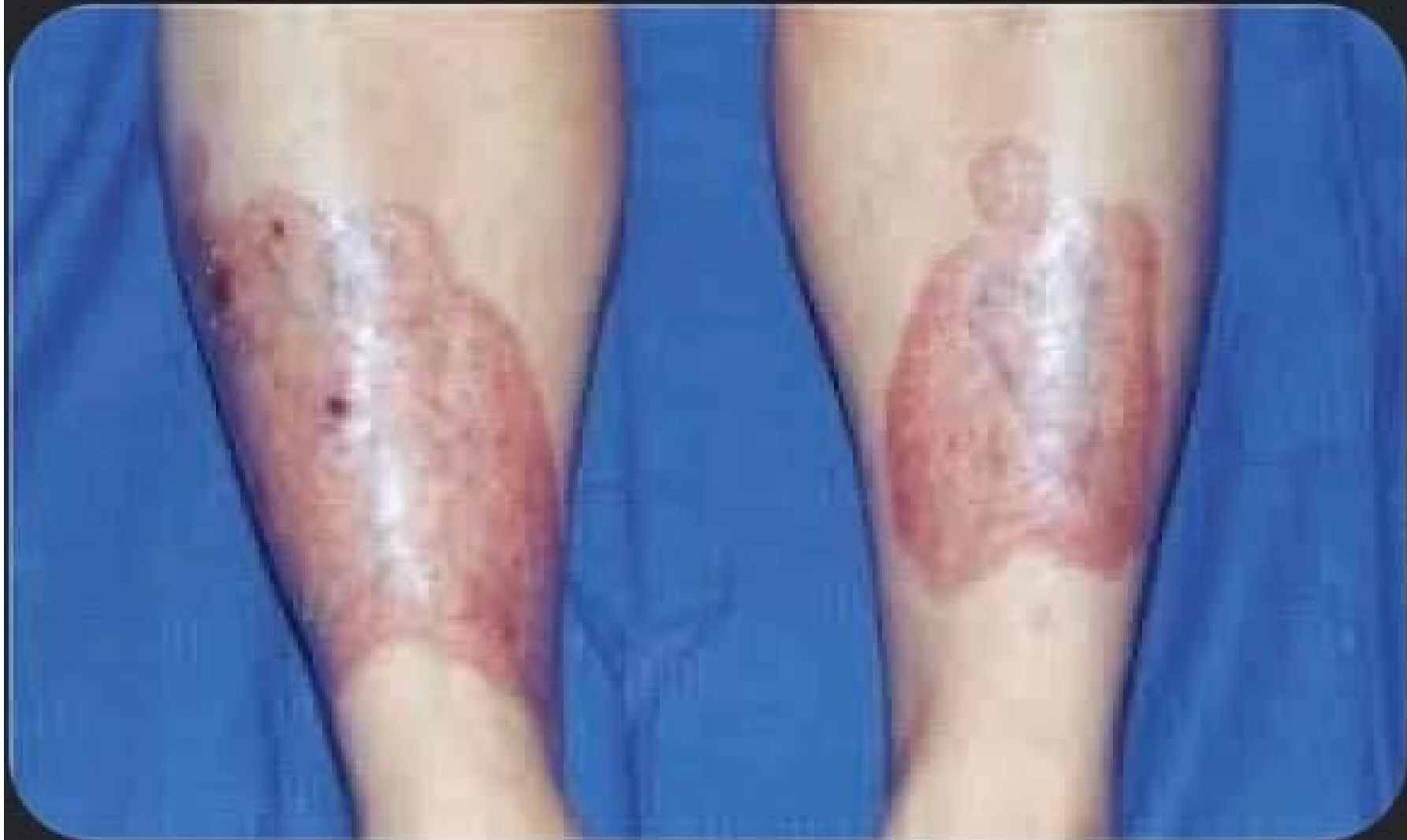

peau d'orange breast case: no discharge
and hot and tender: inflammatory breast
ca

3w Like Reply

[REDACTED]
Boy presenting with this rash after a
strep infection: erythema marginatum

