

Final exam

Q1

- Pt presented with pain in the lower limbs, which stops immediately after standing, what do you call this symptom?
-

Q2

- What is the name of the artery which is palpated in the photo?



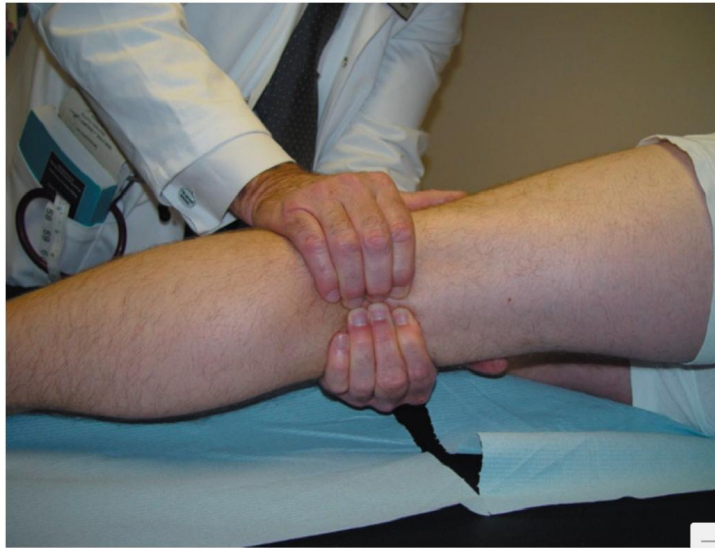

Q3

- Describe the leg veins of this pt



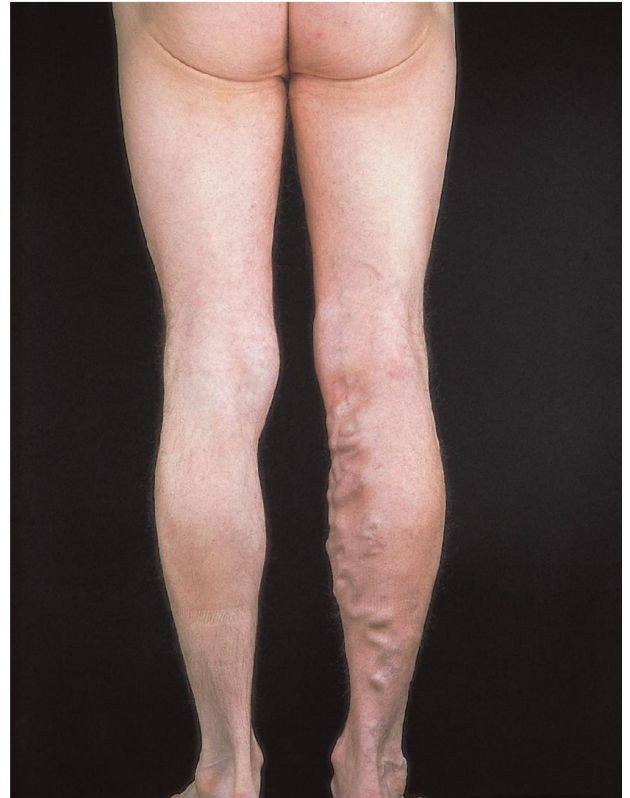

Q4

- What is the name of this triangle?



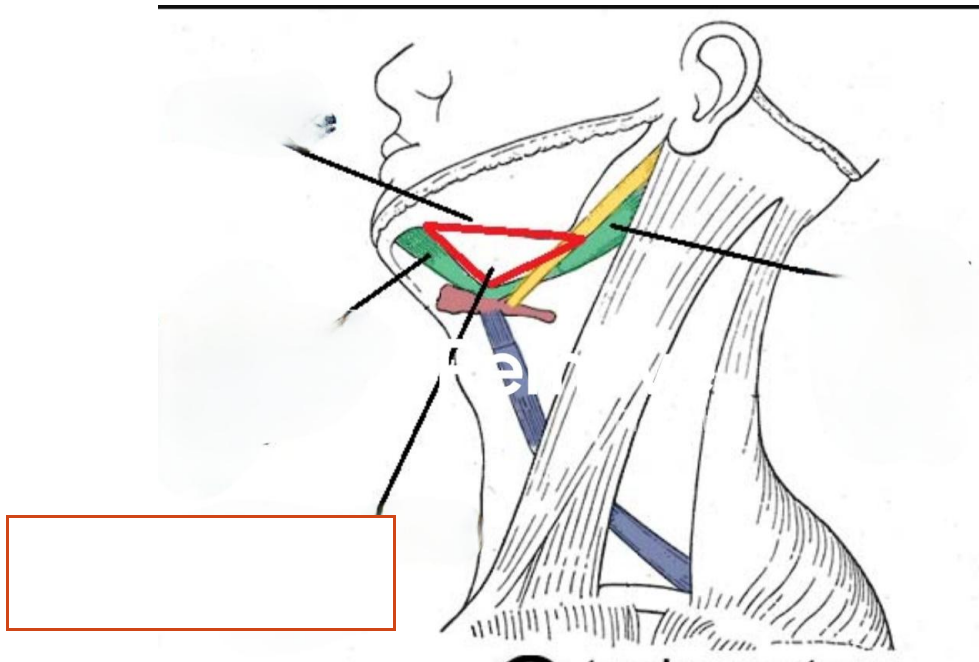

Q7

- What are the three things you palpate for anteriorly in the thyroid examination ?

Q8

55 female pt, on routine breast exam, this finding was present on inspection, name it



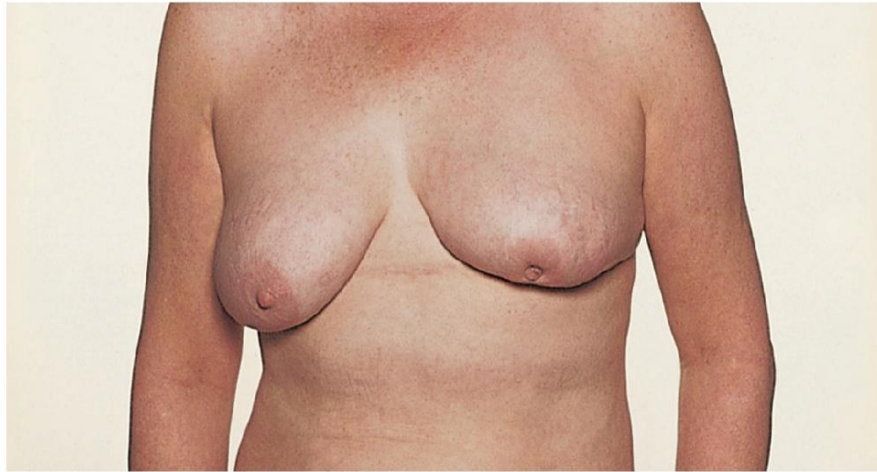

Q9

- 23 y.o male pt, presented with inguinal swelling, that increase in size with cough, what is your diagnosis?

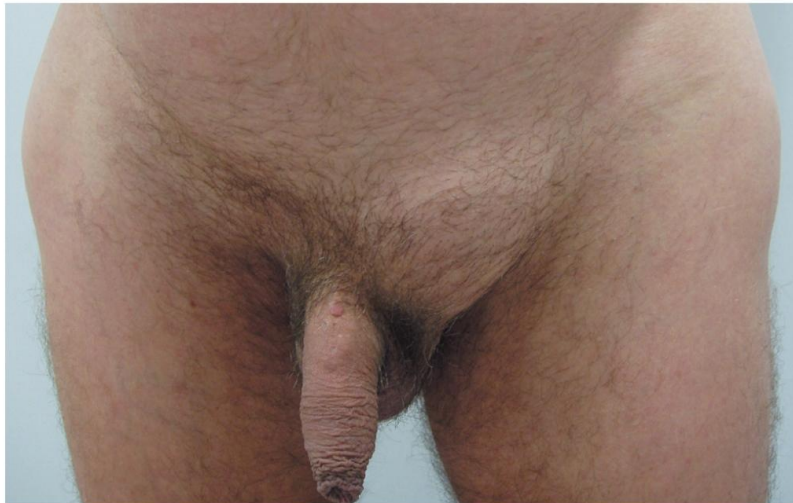

Q10

- What do you look for in superficial palpation of the abdomen?

Q11

- What is this region?



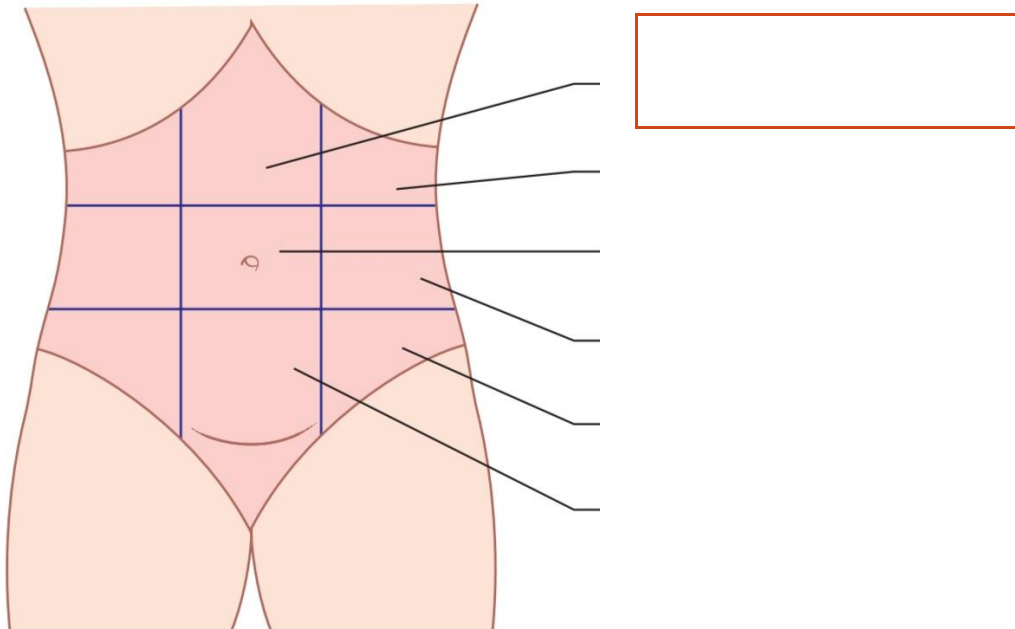

Q12

- What is the meaning of "pain radiation"?

Q13

- What is the definition of diarrhea?

Q14

- What is the definition of hesitancy?

Q15

- Where do you look for jaundice ?

Q16

- Mention 2 important things to do before starting physical examination?

Q17

- When do you percuss the abdomen, what do you look for?

Q18

- What is the first physical test you do, when you suspect that a neck mass is related to the thyroid?

Q19

- What is the favourable position for breast exam?

Q20

- What is the characteristic of visceral pain?

Q21

- By inspection, what is this finding?



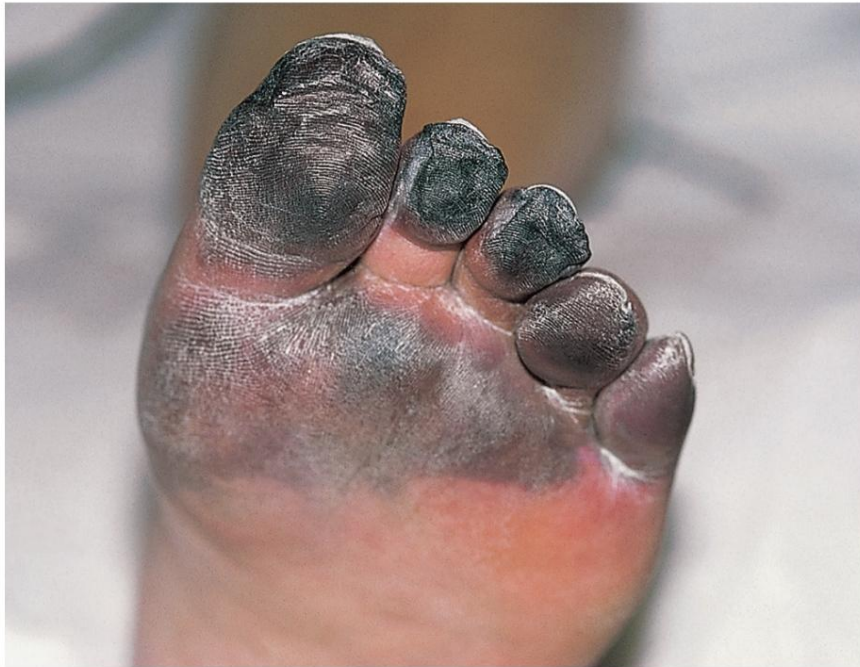

Q22

- When you palpate the hands of a pt with thyroid problem, mention 2 findings you look for?